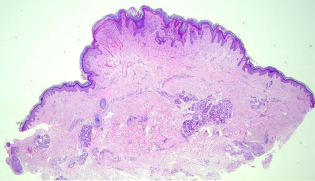
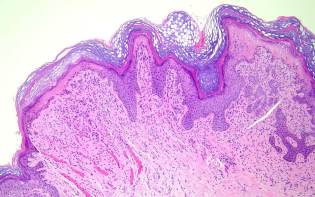
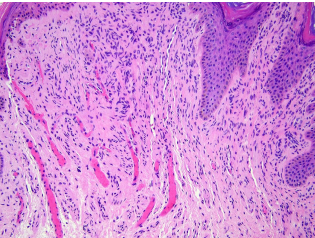
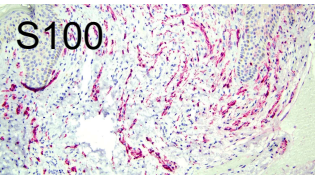
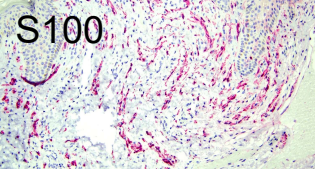


日期	時間	活動	Case of the week	
10/30 週一				
10/31 週二	08:00-08:30	※ 研究專題討論會 R1 侯秉宸 / VS 許釗凱 (3F門診討論室) 【全科人員】 The inflammatory footprint in epidermolysis bullosa pruriginosa: a case series in NCKUH	73-year-old female with an asymptomatic skin-colored papule on the right forearm for years.	
	08:30-09:00	※ 出院病例討論會		
11/1 週三	08:00-09:00	※ 住診教學 / VS 朱家葆 (11B討論室) 【Clerks, PGYs, Rs】	   	
	13:00-15:00	※ 臨床病理討論會 (括弧內為討論重點)		R2 曾怡倫 / VS 李玉雲 (3F門診討論室) 【全科人員】
		1. Skin, chest, left; biopsy: Vacuolar interface dermatitis with keratinocyte necrosis (The clinicopathological review of GVHD)		/ VS 廖怡貞
		2. Skin, abdomen, left, biopsy: Psoriasiform dermatitis with atypical lymphocytes, favor pityriasis lichenoides (The clinicopathological review of pityriasis lichenoides)		/ VS 廖怡貞
		3. Skin, lower limb, left; biopsy: Primary cutaneous CD30+ T-cell lymphoproliferative disorder, suggestive of lymphomatoid papulosis type E (The clinicopathological review of lymphomatoid papulosis type E)		/ VS 楊朝鈞
4. Scalp, vertex, biopsy: Seborrheic keratosis. (The clinicopathological review of clonal seborrheic keratosis)	/ VS 王德華			
5. Skin, lower leg, left, biopsy: Necrobiosis lipoidica diabetorum (The clinicopathological review of Necrobiosis lipoidica diabetorum)	/ VS 杜威廷			
6. Skin, nasolabial fold, left, excision: Compatible with xanthogranuloma (The clinicopathological review of xanthogranuloma)	/ VS 何英右			
15:30-16:30	※ 外賓演講 馬偕紀念醫院皮膚部 吳南霖醫師(3F門診討論室) The keratinocyte as a model for research of skin inflammation			
11/2 週四	08:00-08:30	※ 皮膚外科期刊討論會 R1 張藝瀚 / VS 何英右 (3F門診討論室) 【全科人員】 Triple Therapy Protocol for Primary and Secondary Auricular Keloids: A Prospective Outcome Evaluation. <i>Dermatologic Surgery</i> 49(9):p 838-843, September 2023.		
	08:30-09:00	※ 醫學期刊討論會 R2 賴奕慈 / VS 趙曉秋 (3F門診討論室) 【全科人員】 Diagnosis and Management of Alopecia Areata: A Saudi Expert Consensus Statement (2023). <i>Dermatol Ther (Heidelb)</i> . 2023 Oct;13(10):2129-2151.		
11/3 週五	08:00-09:00	※ 住院醫師讀書會: Fitzpatrick 9e Ch. 19 & 21 R1 張藝瀚 (3F門診討論室) 【住院醫師】		
11/4 週六		※ 值班主治醫師查房		
11/5 週日			Answer for last week: Subungual Bowen disease	