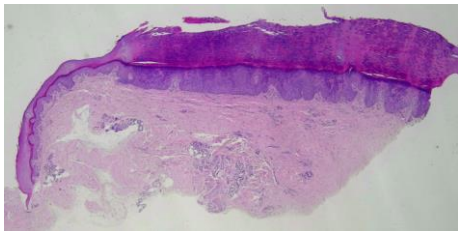
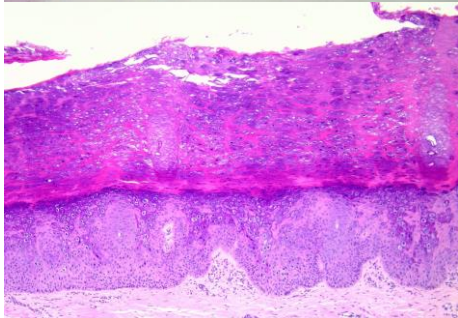
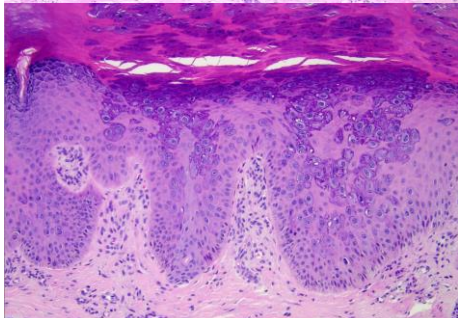
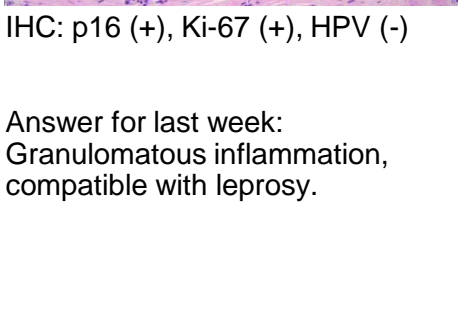


週	日期	時間	活動	Case of the week
一	08/19			
二	08/20	08:00-08:30	※ 臨床病例討論會 R1 李孟羚 (3F門診討論室) 【全科人員】 1. Review of acute purpura fulminant in sepsis patients VS 何英右 2. Review of toxic effect of venom of bee and wasp stings R4 王瀚棠	A 70 y/o F presented with a chronic on-and-off solitary juicy brownish plaque on left foot inner side. 
		08:30-09:00	※ 出院病例討論會 R1 鄭宇宸 (3F門診討論室) 【全科人員】	
三	08/21	08:00-09:00	※ 住診教學 VS 杜威廷 (3F門診討論室) 【Clerks, PGYs, Rs】 ※ 臨床病理討論會 (括弧內為討論重點) R2 張藝瀚 / VS 李玉雲 (3F門診討論室) 【全科人員】	  
		13:00-15:00	1. Skin, prepuce; biopsy: Penile melanosis. (The clinicopathology review of genital melanotic macule.) /VS 許釗凱 2. Skin, leg, left, biopsy: Spongiotic psoriasiform hyperplasia with foreign body granuloma and tattoo pigments. (The clinicopathology review of tattoo-associated skin reactions.) /VS 王德華 3. Skin, right pubic area, biopsy: Extramammary Paget's disease. (The clinicopathology review of extramammary Paget's disease.) /VS 杜威廷 4. Skin, eyebrow, right, excision: Folliculosebaceous cystic hamartoma. . (The clinicopathology review of folliculosebaceous cystic hamartoma.) /R4 葉芮苙 5. Skin, wrist, left, biopsy: Spongiotic psoriasiform dermatitis with intraepidermal blister formation. (The clinicopathology review of atypical hand-foot-mouth disease.) /VS 杜威廷 6. Skin, arm, left; biopsy: Dilated vessels, compatible with telangiectasia macularis multiplex acquisita (TMMA). (The clinicopathology review of telangiectasia macularis multiplex acquisita.) /VS王德華	
			※ 期刊討論會 (3F門診討論室) 【全科人員】	
		08:00-09:00	1. Exosomes: The emerging mechanisms and potential clinical applications in dermatology. Int J Biol Sci. 2024 Feb 25;20(5):1778-1795 R2 張藝瀚 / VS 趙曉秋 2. A comprehensive review of the medical and cosmetic applications of exosomes in dermatology. J Cosmet Dermatol. 2024 Apr;23(4):1224-1228. R4 葉芮苙 / VS 趙曉秋	
			IHC: p16 (+), Ki-67 (+), HPV (-)	
			Answer for last week: Granulomatous inflammation, compatible with leprosy.	
四	08/22			
五	08/23	08:00-09:00	※ 住院醫師讀書會: (3F門診討論室) 【Rs】 Fitzpatrick 9e Ch. 92, 93, 94, 95 R3 賴奕慈	
六	08/24			
日	08/25		※ 值班主治醫師查房	