週	日期	時間	活動	Case of the week
一	4/07	08:30-09:00	※ 小科會 VS 楊朝鈞 (3F門診討論室) 【Rs】	A middle age man presented with mild itching annular reddish plaques on nape, dorsal hands and abdomen for years.
		12:00-13:00	※ 皮膚癌團隊會議 (3F門診討論室) 【全科人員】	
二	4/08	08:00-08:30	※ 研究討論會 VS 王德華 (3F門診討論室) 【全科人員】 Develop a PDT-mediated cancer vaccine for advance melanoma	
		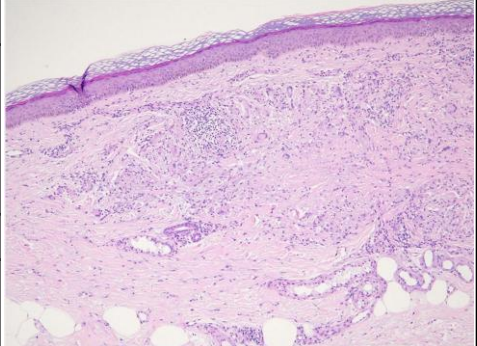 08:30-09:00	※ 臨床討論會 R1 李孟羚 (3F門診討論室) 【全科人員】 1. Overview of a Case of VEXAS Syndrome /VS 何英右 2. Overview of a Case of Talon Noir (Black Heel): A Benign Mimicker of Acral Melanoma /VS 王德華	
三	4/09	08:00-09:00	※ 住診教學 VS 朱家葆 (11B會議室) 【Clerks, PGYs, Rs】	 
		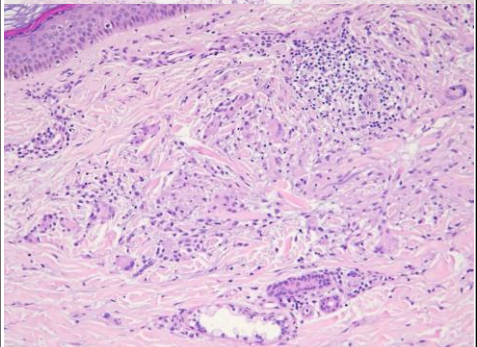 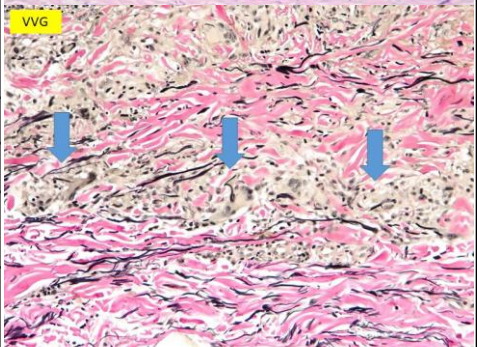 13:00-15:00	※ 臨床病理討論會 (括弧內為討論重點) R2 張藝瀚 / VS 李玉雲 (3F門診討論室) 【全科人員】 1. Skin, vertex scalp, biopsy: Erosive pustular dermatosis with a few fungal spores in the superficial keratin layer. (The clinicopathology review of erosive pustular dermatosis of the scalp.) /VS 朱家葆 2. Skin, auricle, left; biopsy: Basaloid carcinoma, suggestive of melanocytic matrical carcinoma. (The clinicopathology review of melanocytic matrical carcinoma.) /VS 劉威廷 3. Skin, hand, right; biopsy: Interstitial dermatitis with neutrophilic and eosinophilic infiltration. (The clinicopathology review of Well's syndrome and Sweet syndrome.) /VS 何英右 4. Skin, neck, right, biopsy: Spongiotic psoriasiform dermatitis. (The clinicopathology review of actinic reticuloid.) /R4 王瀚棠 5. Skin, lip, lower, biopsy with direct immunofluorescence: Lichenoid interface dermatitis. (The clinicopathology review of lichenoid lupus erythematosus.) /R3 賴奕慈 6. Skin, scrotum, left, shave biopsy: Papillary squamous hyperplasia. (The clinicopathology review of epidermolytic acanthoma.) /VS 楊朝鈞	
		15:30-16:30	※ 廠商演講: Konica HS2 超音波產品介紹 (3F門診討論室) 【全科人員】	
		17:30-18:00	※ 科部會議 (線上) 【VS, CR】	
		08:00-09:00	※ 全院臨床病理討論會: A 65-year-old man with recurrent skin lesions and worsening pancytopenia for several months. (第四講堂) 【全科人員】	
		08:00-09:00	※ 住院醫師讀書會: Fitzpatrick 9e Ch. 148, 149 (3F門診討論室) 【Rs】 R2 張藝瀚	
六	4/12		※ 值班主治醫師查房	Answer for last week: atypical hand-foot-mouth disease.
日	4/13			