週	日期	時間	活動	Case of the week
一	4/21			A young female presented with a papillomatous tumor on buttock.
二	4/22	08:00-08:30	※ 研究討論會 (3F門診討論室) 【全科人員】 Efficacy and Safety of Intralesional Interleukin-2 (IL-2) Injection in Advanced Melanoma: A Systematic Review R1 李孟鈴 /VS 王德華	
		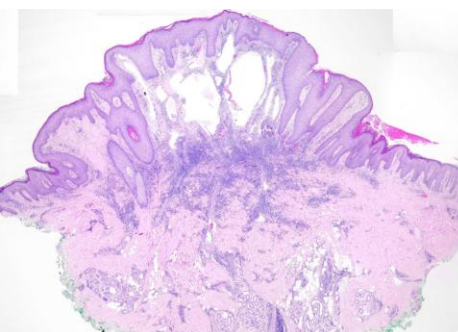 08:30-09:00	※ 出院討論會 R1 鄭宇宸 (3F門診討論室) 【全科人員】	
三	4/23	08:00-09:00	※ 住診教學 VS 朱家葆 (11B會議室) 【Clerks, PGYs, Rs】	
		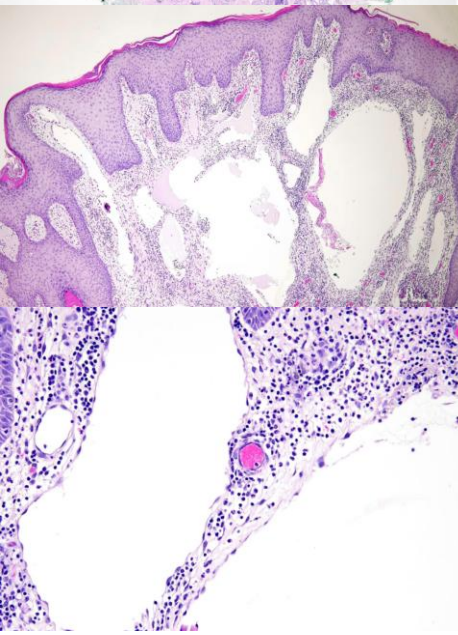 13:00-15:00	※ 臨床病理討論會 (括弧內為討論重點) R2 張藝瀚 / VS 李玉雲 (3F門診討論室) 【全科人員】	
			1. Skin, occipital, left; excision: Cutaneous mixed tumor (chondroid syringoma). (The clinicopathology review of chondroid syringoma.) /VS 楊朝鈞	
			2. Scalp, biopsy: Fibrosing granulation tissue with suppurative granulomatous inflammation. (The clinicopathology review of dissecting cellulitis of the scalp vs folliculitis decalvans.) /R4 王瀚棠	
			3. Skin, leg, left, biopsy: Compatible with pigmented purpuric dermatosis. (The clinicopathology review of pigmented purpuric dermatosis.) /VS 楊朝鈞	
			4. Skin, thigh, right; excision: Vascular malformation. (The clinicopathology review of angiokeratoma) /VS 劉威廷	
四	4/24	08:00-08:30	5. Skin, thigh, left; biopsy: Consistent with lymphomatoid papulosis (see description and note). (The clinicopathology review of lymphomatoid papulosis) /VS 李玉雲	Answer for last week: Angioinvasive aspergillosis
			6. Skin, thumb, right, excision: Giant cell tumor of tendon sheath. (The clinicopathology review of giant cell tumor of tendon sheath) /VS 林謙	
		15:15-16:15	※ 廠商演講 晨欣國際 蓓比U音波拉提	
五	4/25	08:00-08:30	※ 期刊討論會 R1 李孟鈴 /VS 何英右 (3F門診討論室) 【全科人員】 1. Surgical Approach to Hidradenitis Suppurativa (Actas Dermosifiliogr. 2025 Feb 15:S0001-7310(25)00094-8)	
		08:30-09:00	※ 外訓醫師報告 (3F門診討論室) 【全科人員】 Acne vulgaris的局部治療效果比較 慈濟家醫 R2 何丞皓 /VS 杜威廷	
六	4/26	08:00-09:00	※ 住院醫師讀書會: Fitzpatrick 9e Ch. 158, 160 (3F門診討論室) 【Rs】 R3 賴奕慈	
日	4/27		※ 值班主治醫師查房	