值班 VS 朱家葆醫師		2025 Weekly Schedule of NCKUH Dermatology Department			R4 王瀚棠/ VS 楊朝鈞	
週	日期	時間	活動		Case of the week	
一	4/28				A middle-aged man presented with scaring itching patchy hair loss for years. 	
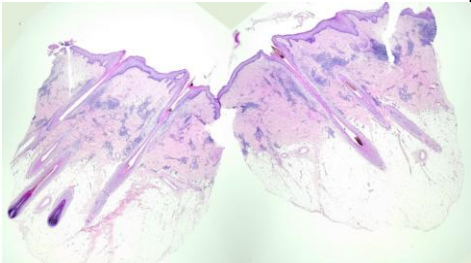

二	4/29	08:00-08:30	※ 期刊討論會 Atypical mucocutaneous manifestations of MPOX: A systematic review (J Dermatol . 2025 Feb;52(2):228-238) R2 張藝瀚 / VS 廖怡貞 (3F門診討論室) 【全科人員】			
		08:30-09:00	※ 外訓醫師報告 職業性皮膚病診斷和認定 (3F門診討論室) 【全科人員】 成大老年R 李欣玲 / VS 朱家葆			
三	4/30	08:00-09:00	※ 住診教學 VS 朱家葆 (11B會議室) 【Clerks, PGYs, Rs】		 	
		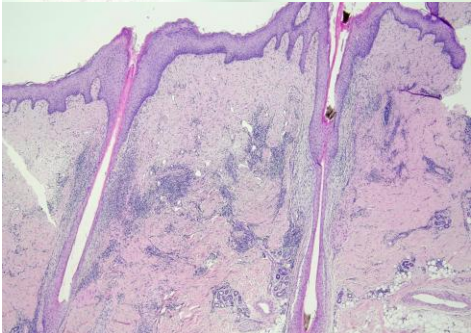 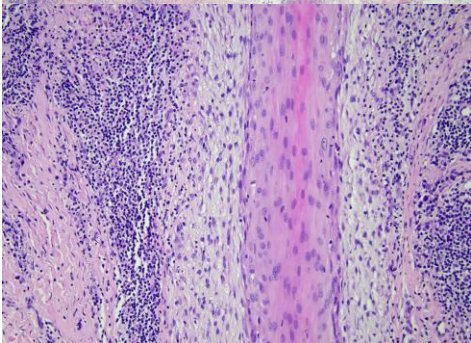 13:00-15:00	※ 臨床病理討論會 (括弧內為討論重點) R2 張藝瀚 / VS 李玉雲 (3F門診討論室) 【全科人員】			
			1. Skin, ear auricle, right, excision: Hemangioma, arteriovenous type. (The clinicopathology review of intravascular angioleiomyoma.) IVS 林謙			
			2. Skin, abdomen, left; biopsy with direct immunofluorescence: Suggestive of staphylococcal scalded skin syndrome (The clinicopathology review of staphylococcal scalded skin syndrome.) IVS 何英右			
			3. Skin, forehead, right; excision: Compatible with angiolymphoid hyperplasia with eosinophilia (epithelioid hemangioma) with focally increased CD30-positive lymphoid cells (see description and note). (The clinicopathology review of angiolymphoid hyperplasia with eosinophilia (epithelioid hemangioma).) IVS 王德華			
			4. Skin, calf, left, biopsy: Compatible with necrobiosis lipoidica. (The clinicopathology review of necrobiosis lipoidica.) IVS 王德華			
5. Skin, lateral palm, right; biopsy: Superficial perivascular dermatitis. (The clinicopathology review of focal acral hyperkeratosis.) IVS 楊朝鈞						
6. Skin, finger, right; biopsy with direct immunofluorescence: Granulomatous dermatitis (see description and note) (The clinicopathology review of syphilitic juxta-articular nodes (secondary syphilis).) IVS 許釗凱						
四	5/01					
五	5/02	08:00-09:00	※ 住院醫師讀書會: Fitzpatrick 9e Ch. 159 (3F門診討論室) 【Rs】 R3 曾怡倫			
六	5/03					
日	5/04		※ 值班主治醫師查房 (周末值班主治醫師: VS 楊朝鈞)		Answer for last week: lymphangioma circumscriptum	