週		日期	時間	活動	Case of the week				
一	5/05	12:00-13:00	※ 皮膚癌團隊會議 (3F門診討論室)【全科人員】			A 89-year-old female had upper airway symptoms 1 week ago, then develop generalized painful blistering eruption for 1 day.			
二	5/06	08:00-08:30	※ 臨床討論會 R1 李孟矜 (3F門診討論室)【全科人員】 1. Injection Site Considerations for Lymphatic Mapping: A Heel Melanoma Case /VS 劉威廷 2. Overview of Zoster sine herpete /R4 王瀚棠						
		08:30-09:00	※ 出院討論會 R1 鄭宇宸 (3F門診討論室)【全科人員】						
三	5/07	08:00-09:00	※ 住診教學 VS 杜威廷 (11B會議室)【Clerks, PGYs, Rs】			  			
		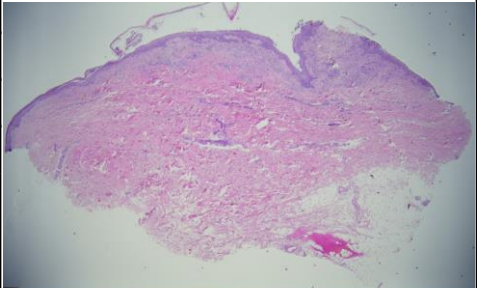 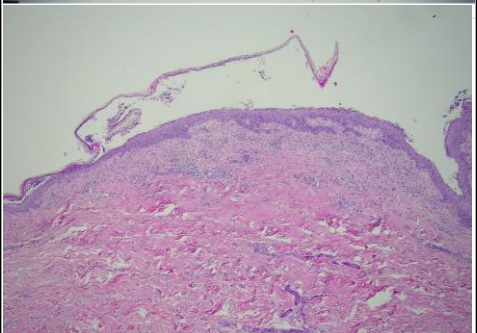 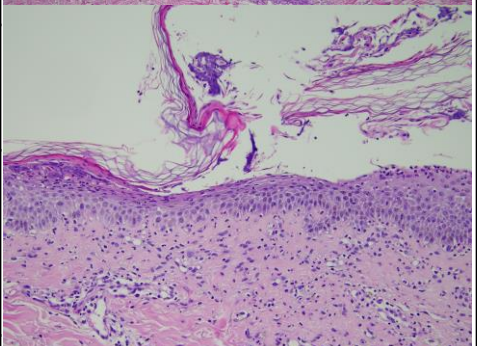 13:00-15:00	※ 臨床病理討論會 (括弧內為討論重點) R2 侯秉宸 / VS 李玉雲 (3F門診討論室)【全科人員】 1. Skin, leg, right; biopsy: Unusual thrombo-angiitis with features of eosinophilic granuloma. (The clinicopathology review of superficial thrombophlebitis.) /VS 劉威廷 2. Skin, left leg; biopsy:Compatible with hand-foot syndrome. (The clinicopathology review of hand foot skin reaction.) /VS 許釗凱 3. Nail bed, big toe, right, biopsy: Compatible with onychopapilloma. (The clinicopathology review of onychopapilloma.) /VS 杜威廷 4. Skin, lower leg, left, excision: Perineurioma (The clinicopathology review of perineurioma.) /VS 杜威廷 5. Skin, middle finger, left; biopsy: Perivascular and periadnexal dermatitis. (The clinicopathology review of pernio.) /R4 王瀚棠 6. Skin, arm, left; biopsy: Pustular psoriasis. (The clinicopathology review of elderly-onset generalized pustular psoriasis.) /R4 葉芮妤						
		08:00-08:30	※ 皮膚外科期刊討論會 /R1 鄭宇宸 (3F門診討論室)【全科人員】 Surgical Management of Difficult Nail Glomus Tumors (Skin Appendage Disord (2024) 10 (4): 254–261)						
		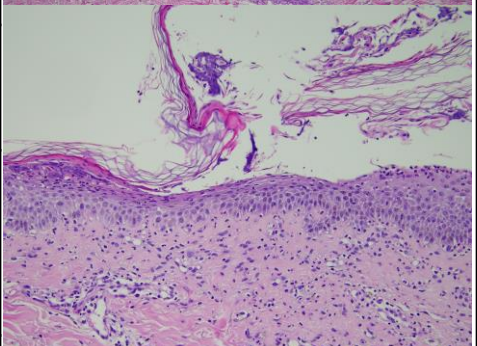 08:30-09:00	※ 期刊討論會 /VS 趙曉秋 (3F門診討論室)【全科人員】 Vaccines in Dermatology—Present and Future: A Review (Vaccines (Basel). 2025 Jan 26;13(2):125) R2 侯秉宸						
		五	5/09	08:00-09:00	※ 住院醫師讀書會: Fitzpatrick 9e Ch. 159 (3F門診討論室)【Rs】 R3 曾怡倫				
		六	5/10		※ 值班主治醫師查房				
日	5/11					Answer for last week: Folliculitis decalvans.			