週	日期	時間	活動	Case of the week
一	5/12	08:30-09:00	※ 小科會 VS 楊朝鈞 (3F門診討論室) 【Rs】	A subungual hyperkeratotic mass over medial site of right big toenail for unknown period
二	5/13		※ 臨床討論會 R1 鄭宇宸 (3F門診討論室) 【全科人員】	
		08:00-08:30	1. Acanthosis nigricans associated with FGFR3 variant /VS楊朝鈞 2. Association between Cardiofaciocutaneous syndrome and malignant melanoma /VS楊朝鈞	
三	5/14	08:30-09:00	※ 出院討論會 R1 李孟羚 (3F門診討論室) 【全科人員】	  
		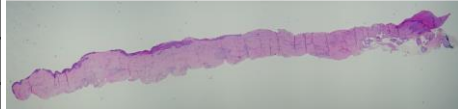 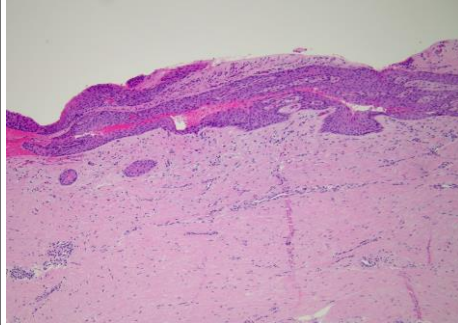 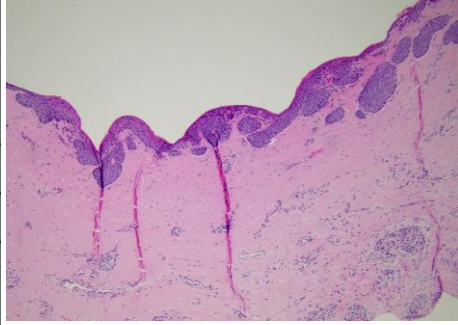 08:00-09:00	※ 住診教學 VS 杜威廷 (11B會議室) 【Clerks, PGYs, Rs】	
			※ 臨床病理討論會 (括弧內為討論重點) R2 侯秉宸 / VS 李玉雲 (3F門診討論室) 【全科人員】	
		13:00-15:00	1. Skin, dorsal hand, left, biopsy: Granulomatous dermatosis. (The clinicopathology review of annular elastolytic giant cell granuloma.) /VS 廖怡貞	
			2. Skin, antecubital fossa, right; excision: Lobular capillary hemangioma/ pyogenic granuloma. (The clinicopathology review of deep seated pyogenic granuloma and differential diagnosis) /VS 趙曉秋	
			3. Skin, vertex scalp, biopsy: Dissecting cellulitis with focal suppurative folliculitis. (The clinicopathology review of dissecting cellulitis of the scalp) /VS 何英右	
			4. Skin, thigh, right; biopsy:Slight psoriasiform dermatitis, compatible with Netherton syndrome. (The clinicopathology review of Netherton syndrome.) /VS 許釗凱	
			5. Skin, lower leg, right; biopsy: Extracellular mucin deposition, suggestive of papular and nodular mucinosis. (The clinicopathology review of pretibial myxedema.) /VS 趙曉秋	
			6. Skin, temporal scalp, right, biopsy:Scarring alopecia. (The clinicopathology review of lichen sclerosis et atrophicus with morphea.) /VS 楊朝鈞	
		17:30-18:00	※ 科部會議 (線上) 【VS, CR】	
四	5/15	08:00-08:10	※ NP衛教 NP 高鳳吟 / R2 侯秉宸 (3F門診討論室) 【全科人員】	  
		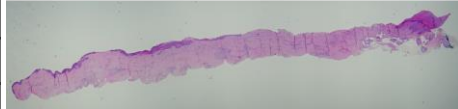 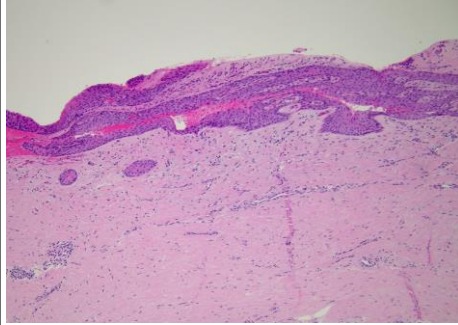 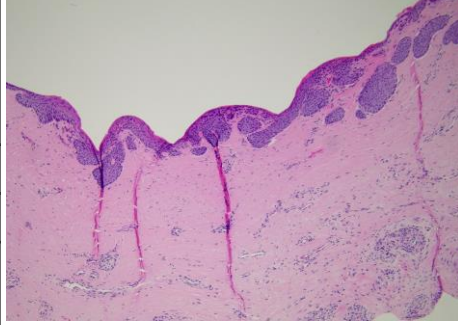 08:10-08:35	※ PGY seminar PGY林淳鈺/ VS王德華(3F門診討論室) 【全科人員】 Successful treatment of Bowen's disease with daylight PDT.	
		08:35-09:00	※ 期刊討論會 R1 鄭宇宸/ VS 趙曉秋 (3F門診討論室) 【全科人員】 This Month in JAAD International: April 2025: Options of molluscum contagiosum management (J. Am. Acad. Dermatol. 2025, 92, 704)	
五	5/16	08:00-09:00	※ 住院醫師讀書會: Fitzpatrick 9e Ch. 164, 165 (3F門診討論室) 【Rs】 R2 張藝瀚	Answer for last week: Staphylococcal scalded skin syndrome (SSSS)
六	5/16		※ 值班主治醫師查房	
日	5/17			