週	日期	時間	活動	Case of the week
一	5/19			One asymptomatic flesh-colored papule and one flesh-colored annular plaque over left dorsal hand for 2+ years.
二	5/20	08:00-08:30	※ 專題演講 (Mary Sun) VS 楊朝鈞 (3F門診討論室) 【全科人員】 Development and validation of a novel Ichthyosis severity assessment instrument	
		08:30-09:00	※ 出院病例討論會 R1 李孟矜 (3F門診討論室) 【全科人員】	
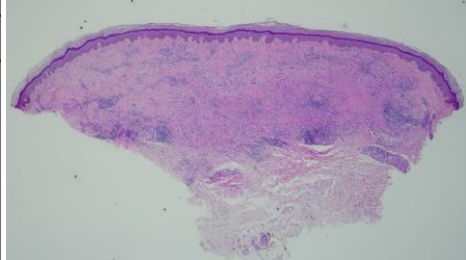

三	5/21	08:00-09:00	※ 住診教學 VS 杜威廷 (11B會議室) 【Clerks, PGYs, Rs】	
		13:00-15:00	※ 臨床病理討論會 (括弧內為討論重點) R2 侯秉宸 / VS 李玉雲 (3F門診討論室) 【全科人員】 1. Skin, palm, left, biopsy: Compatible with atypical hand-foot-and-mouth disease with the unusual feature of eosinophilia. (The clinicopathology review of atypical hand foot mouth disease.) IVS 許釗凱 2. Skin, back, lower, biopsy: Superficial perivascular dermatitis consistent with pityriasis lichenoides. (The clinicopathology review of pityriasis lichenoides.) IVS 杜威廷 3. Skin, upper back, left, excision: Hidrocystoma with focal change of cystadenoma. (The clinicopathology review of syringocystadenoma papilliferum.) IVS 劉威廷 4. Skin, vertex; excision: Hidradenoma. (The clinicopathology review of hidradenoma papilliferum.) IVS 趙曉秋 5. Skin, calf, right; biopsy with direct immunofluorescence: Vacuolar interface dermatitis with papillary dermis fibrosis. (The clinicopathology review of epidermolysis bullosa pruriginosa.) IVS 許釗凱 6. Skin, face, right, biopsy: Neutrophilic dermatitis with nuclear dust and focal interface dermatitis. (The clinicopathology review of pediatric Sweet syndrome vs. acute hemorrhagic edema of infancy vs. granuloma faciale.) IVS 楊朝鈞	
		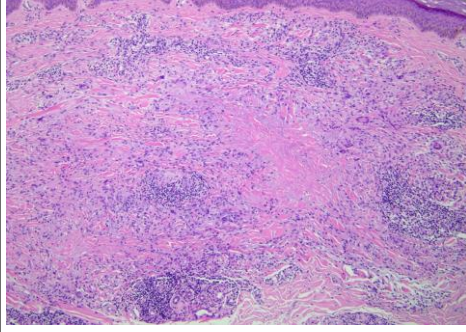 15:30-16:30	※ 廠商演講: 巨興雷射(CO2 閃電飛梭雷射) (3F門診討論室) 【全科人員】	
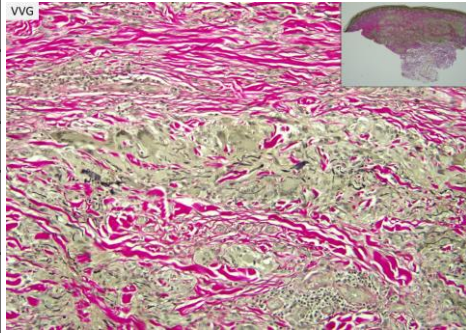

四	5/22	08:00-09:00	※ 全院臨床病理討論會 (第四講堂) 【全科人員】	
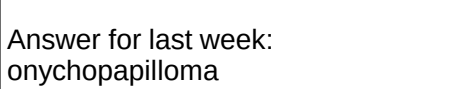

五	5/23	08:00-09:00	※ 住院醫師讀書會: Fitzpatrick 9e Ch. 163 (3F門診討論室) 【Rs】 R1 李孟矜	
六	5/24		※ 值班主治醫師查房	Answer for last week: onychopapilloma
日	5/25			