週	日期	時間	活動	Case of the week
一	5/26			A 1cm indurated nodule over left upper back for unknown period.   
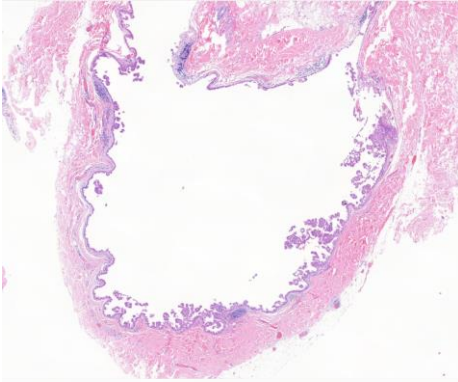

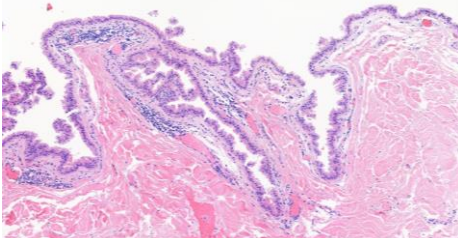

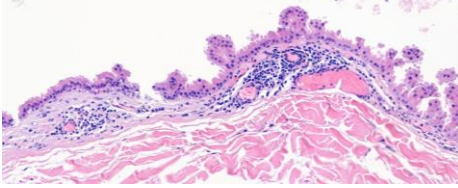

二	5/27	08:00-08:30	※ 研究討論會 R4 王翰棠/ VS 朱家葆 (3F門診討論室) 【全科人員】 Research seminar: Cancer therapy induced psoriasis and the use of biologics/small molecules in cancer patient.	
		08:30-09:00	※ 研究討論會 /VS楊朝鈞 (3F門診討論室) 【全科人員】 Superstable lipid vacuoles endow cartilage with its shape and biomechanics	
三	5/28	08:00-09:00	※ 住診教學 VS 杜威廷 (11B會議室) 【Clerks, PGYs, Rs】	
		13:00-15:00	※ 臨床病理討論會 (括弧內為討論重點) R2 侯秉宸 / VS 李玉雲 (3F門診討論室) 【全科人員】 1. Skin, perineum, left, biopsy:In favor of irritant contact dermatitis. (The clinicopathology review of irritant contact dermatitis.) /VS 廖怡貞	
			2. Skin, left palm, excision: Granulomatous inflammation with focal foreign body-like material. (The clinicopathology review of foreign body granuloma) /VS 朱家葆	
			3. Skin, left medial sole, biopsy:Spongiotic dermatitis with abundant eosinophils . (The clinicopathology review of prodromal bullous pemphigoid vs. Wells syndrome) /VS 王德華	
			4. Skin, arm, right, biopsy:Suppurative and granulomatous dermatitis. (The clinicopathology review of lichen scrofulosorum vs. micropapillary sarcoidosis.) /VS趙曉秋	
			5. Skin, inguinal, left; excision:Tumoral melanosis, possibly regressed melanoma. (The clinicopathology review of tumoral melanosis.) /VS王德華	
四	5/29	08:00-08:30	※ 外訓醫師報告 家醫科R2劉芳羽 / VS廖怡貞 (3F門診討論室) 【全科人員】 Overview of Weight Loss Management and Dermatological Manifestations Relating to Weight Loss	
		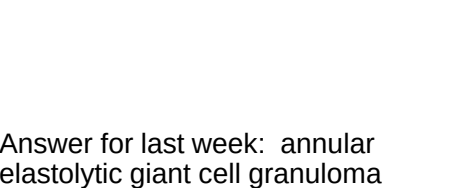 08:30-09:00	※ 期刊討論會 R3 曾怡倫/ VS 趙曉秋 (3F門診討論室) 【全科人員】 Odontogenic cutaneous fistula (BMJ Case Reports CP 2025;18:e263314.)	
五	5/30	08:00-09:00	端午節補休	Answer for last week: annular elastolytic giant cell granuloma
六	5/31			
日	6/01		※ 值班主治醫師查房	