週	日期	時間	活動	Case of the week
一	06/02	12:00-13:00	※ 皮膚癌症團隊會議 (3F門診討論室)【皮膚癌團隊】	A middle-aged male presented with two erythematous nodules on the right forehead for 8-9 months.   
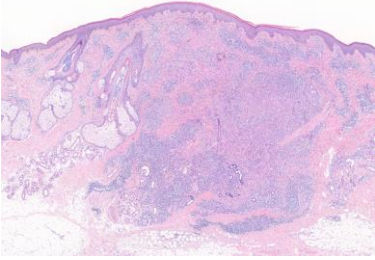

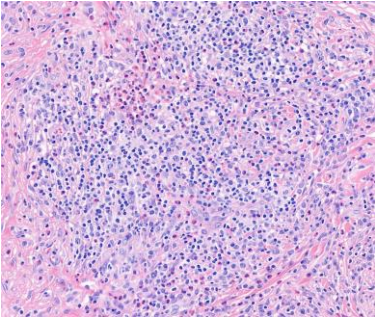

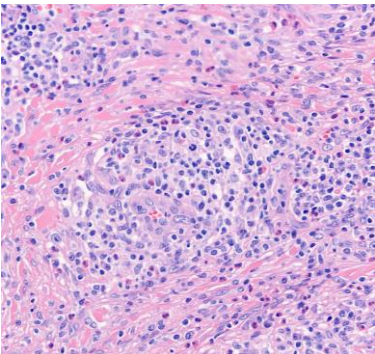

二	06/03		※ 臨床病例討論會 R1 鄭宇宸 (3F門診討論室)【全科人員】	
		08:00-08:30	1. Diagnosis and management of subungual verruca /VS 杜威廷 2. Epidemiologic features and therapeutic strategies of kerion /VS 林謙	
		08:30-09:00	※ 出院病例討論會 R1 李孟羚 (3F門診討論室)【全科人員】	
		08:00-09:00	※ 住診教學 VS 林謙 (3F門診討論室)【Clerks, PGYs, Rs】	
三	06/04		※ 臨床病理討論會 (括弧內為討論重點) R2 侯秉宸 / VS 李玉雲 (3F門診討論室)【全科人員】	 
		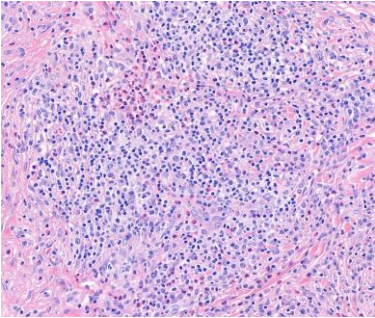 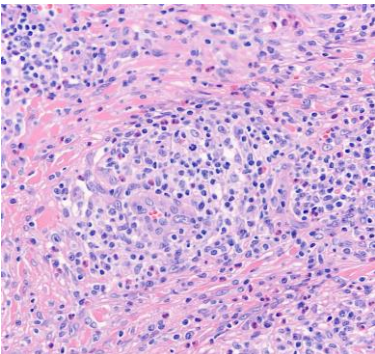 13:00-15:00	1. Skin, scalp, excision: Malignant epithelial tumor with sebaceous differentiation (The clinicopathology review of sebaceoma vs. sebaceous carcinoma) /VS 杜威廷	
			2. Skin, forearm, left, excision: Mucinosis, focal (The clinicopathology review of cutaneous focal mucinosis) /VS 王德華	
			3. Skin, dorsal foot, left; biopsy: Papillated epidermal hyperplasia (The clinicopathology review of porokeratotic eccrine ostial and dermal ductal nevus and epidermal nevus) /VS 許釗凱	
			4. Skin, leg, right (nodular lesion); biopsy: Increased extracellular mucin deposition, compatible with mucinosis (The clinicopathology review of obesity associated lymphohematous mucinosis) /VS 楊朝鈞	
			5. Skin, abdomen, biopsy: Psoriasiform dermatitis (The clinicopathology review of pityriasis rubra pilaris) /VS 楊朝鈞	
			6. Skin, left leg, biopsy: Vacuolar interface dermatitis (The clinicopathology review of toxic erythema of chemotherapy) /VS 廖怡貞	
四	06/05	08:00-08:30	※ 皮外期刊討論會 R2 侯秉宸 / VS 劉威廷 (3F門診討論室)【全科人員】 Evaluation and diagnosis of longitudinal melanonychia: A clinical review by a nail expert group (EClinicalMedicine. 2024 Dec 4;78:102960.)	
		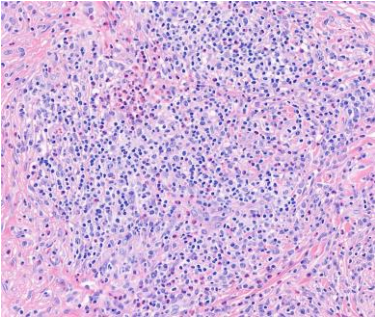 08:30-09:00	※ 期刊討論會 R4 王瀚棠 / VS 王德華 (3F門診討論室)【全科人員】 Soluble PD-L1 predicts tumor response and immune-related adverse events in patients with advanced melanoma treated with anti-PD-1 antibodies (J Dermatol. 2024 Jun;51(6):807-815.)	
		16:00-17:00	※ 皮膚整外聯合病理討論會 (3F門診討論室)【全科人員】	
五	06/06	08:00-09:00	※ 住院醫師讀書會: Fitzpatrick 9e Ch. 166, 167 R1 鄭宇宸 (3F門診討論室)【Rs】	Answer for last week: syringocystadenoma papilliferum
六	06/07		※ 值班主治醫師查房	
日	06/08	09:00-12:00	※ 114年度第2次雲嘉南區聯合病例討論會	