週	日期	時間	活動	Case of the week	
一	06/16			  	
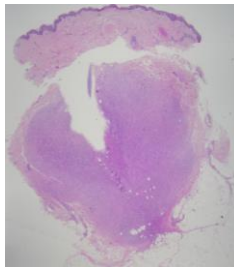

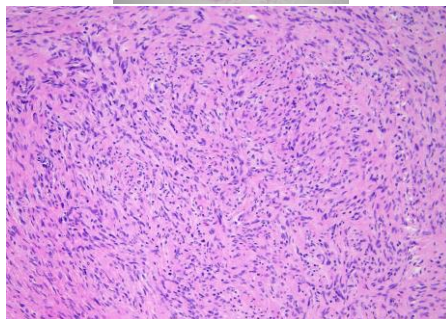

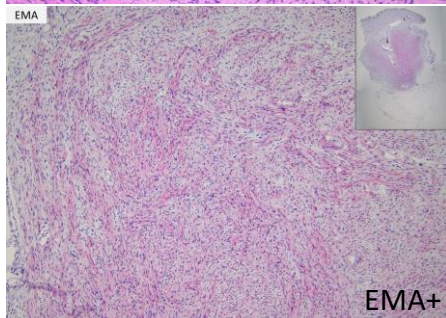

二	06/17	08:10-08:30	※ 皮膚部團體大合照 (成杏廳前)【全科人員】		
		08:30-09:00	※ 出院討論會 R1 鄭宇宸 (3F門診討論室)【全科人員】		
三	06/18	08:00-09:00	※ 住診教學 VS 林謙 (3F門診討論室)【Clerks, PGYs, Rs】		
		13:00-15:00	※ 臨床病理討論會 R1 李孟羚 / VS 李玉雲 (3F門診討論室)【全科人員】		
			1. Skin, abdomen, biopsy: Intravascular large B-cell lymphoma. (The clinicopathology review of intravascular large B-cell lymphoma)		IVS 廖怡貞
			2. Skin, perianal area, shave biopsy: Condyloma acuminatum with features of melanotic macules and candida infection. (The clinicopathology review of condyloma acuminatum with features of melanotic macules)		IVS 廖怡貞
			3. Skin, thigh, right, excision: Clear cell acanthoma. (The clinicopathology review of clear cell acanthoma)		IVS許釗凱
			4. Skin, heel, right, biopsy: Superficial perivascular infiltrate. (The clinicopathology review of livedoid vasculopathy)		IVS 許釗凱
			5. Skin, chest; excision: Squamous cell carcinoma, keratoacanthomatous type. (The clinicopathology review of cutaneous horn)		IVS 杜威廷
		6. Skin, scalp, right; biopsy: Basosquamous carcinoma. (The clinicopathology review of basosquamous carcinoma)	IVS 何英右		
四	06/19	08:00-09:00	※ 全院臨床病理討論會 A 67-year-old woman with progressive leg edema with abdominal fullness for 2 months (第四講堂)【全科人員】	 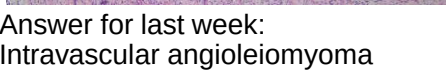 EMA+ Answer for last week: Intravascular angioleiomyoma	
五	06/20	08:00-09:00	※ 住院醫師讀書會: Fitzpatrick 9e Ch. 170, 171 R4 王瀚棠 (3F門診討論室)【Rs】		
六	06/21		※ 值班主治醫師查房		
日	06/22				