週	日期	時間	活動	Case of the week		
一	07/07			A 41 y/o male presented with one drainage openings/pit over midline sacrum for unknown period		
二	07/08	08:00-08:30	※ 臨床病例討論會 R2 侯秉宸/R2 張藝瀚 (3F門診討論室)【全科人員】 1. Clinicopathological review of nodular amyloidosis /VS 王德華 2. Diagnosis and management of orocutaneous fistula /R4 王瀚棠			
		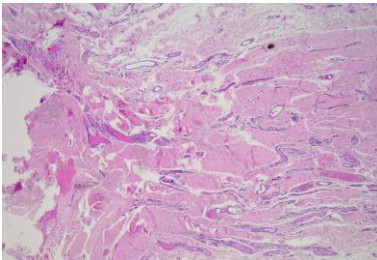 08:30-09:00	※ 出院病例討論會 R1 李孟羚 (3F門診討論室)【全科人員】			
三	07/09	08:00-09:00	※ 住診教學 VS 楊朝鈞 (3F門診討論室)【Clerks, PGYs, Rs】	  		
		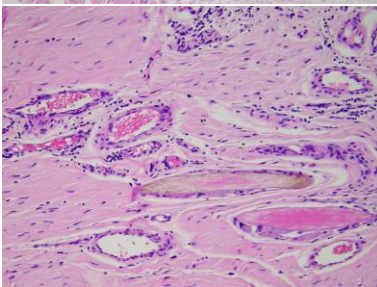 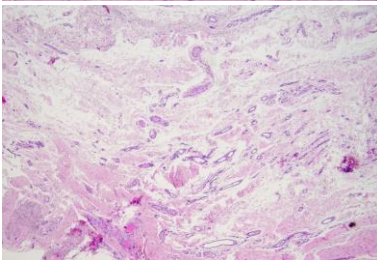  13:00-15:00	※ 臨床病理討論會 (括弧內為討論重點) R1 鄭宇宸 / VS 李玉雲 (3F門診討論室)【全科人員】 1. Skin, nasal bridge, right, excision:Granulomatous inflammation. (The clinicopathology review of sarcoidosis) /VS 楊朝鈞 2. Skin, dorsal hand, left; biopsy: Interstitial neutrophilic dermatitis, suggestive of Sweet syndrome. (The clinicopathology review of sweet syndrome and neutrophilic dermatosis of the dorsal hands) /VS 楊朝鈞 3. Skin, upper thigh, left; excision:Schwannoma (The clinicopathology review of schwannoma) /VS 趙曉秋 4. Skin, abdomen, left; biopsy:Eosinophil-rich dermatitis with superficial ulceration (The clinicopathology review of HIV-associated eosinophilic folliculitis) /VS 許釗凱 5. Skin, periorcular region, left, biopsy: Compatible with lupus erythematosus. (The clinicopathology review of Tumid lupus erythematosus) /VS 林謙 6. Skin, neck, right, excision:Spiradenoma (The clinicopathology review of spiradenoma) /VS 楊朝鈞			
			15:30-16:30		※ 廠商演講 新鐵多膠囊 (補鐵劑) (3F門診討論室)【全科人員】	
			07/10		08:00-08:30	※ 皮膚外科期刊討論會 R3 張藝瀚 / VS 劉威廷 (3F門診討論室)【全科人員】 Intralesional Insulin Is Superior to Intralesional Botulinum Toxin-A in the Treatment of Keloids (Dermatol Surg. 2025 Mar 4;51(6):593-598..)
					08:30-09:00	※ 期刊討論會 R1 李孟羚 / VS 楊朝鈞 (3F門診討論室)【全科人員】 Human scalp hair follicles can ‘taste’: chemosensory signalling via the bitter taste receptor TAS2R4 inhibits hair growth ex vivo (Br J Dermatol. 2025 May 19;192(6):1083-1095.)
			五		07/11	08:00-09:00
六	07/12		※ 值班主治醫師查房	Answer for last week: intravascular lymphoma		
日	07/13					