週	日期	時間	活動	Case of the week
一	07/21			A 0.5 cm verrucous papule on the nearby skin for 2 months.
二	07/22	08:00-08:30	※ PGY Seminar Review of livedoid vasculopathy	
		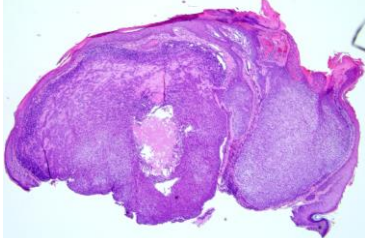 08:30-09:00	※ 出院病例討論會	
三	07/23	08:00-09:00	※ 住診教學	 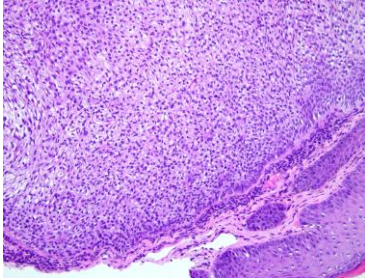 BerEP4 (-)
			PGY2 鄭淳予/VS 許釗凱 (3F門診討論室)【全科人員】	
			R1 李孟矜 (3F門診討論室)【全科人員】	
		08:00-09:00	※ 住診教學	
			VS 楊朝鈞 (3F門診討論室)【Clerks, PGYs, Rs】	
			※ 臨床病理討論會 (括弧內為討論重點)	
			R1 鄭宇宸 / VS 李玉雲 (3F門診討論室)【全科人員】	
四	07/24	13:00-15:00	1. Skin, lower abdomen, right, biopsy: Superficial perivascular dermatitis, possibly drug eruption. (The clinicopathology review of secondary syphilis)	
			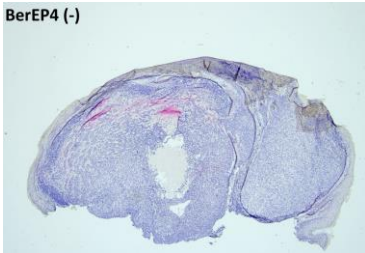 VS 許釗凱	
			2. Skin, thigh, left, biopsy: Ulcer, compatible with reactive perforating collagenosis (The clinicopathology review of acquired reactive perforating collagenosis)	
			VS 許釗凱	
			3. Skin, wrist, left, biopsy: Compatible with lichen sclerosus et atrophicus. (The clinicopathology review of lichen sclerosus et atrophicus)	
			VS 王德華	
			4. Skin, wrist, left; biopsy: Verruca plana. (The clinicopathology review of verruca plana)	
五	07/25		VS 劉威廷	
			5. Skin, vulvar area, right; biopsy: Extramammary Paget disease. (The clinicopathology review of extramammary Paget disease)	
			VS 王德華	
			6. Soft tissue, forearm, right; excision: Nodular fasciitis. (The clinicopathology review of nodular fasciitis)	
六	07/26		VS 杜威廷	
			※ 外訓醫師報告	
			家醫科 R2 李昱/ VS 杜威廷 (3F門診討論室)【全科人員】	
			GLP-1 RAs in Dermatology: Applications and Adverse Events	
日	07/27	08:00-09:00	※ 臨床病例討論會	
			R2 侯秉宸/ R2 張藝瀚 (3F門診討論室)【全科人員】	
			1. Review of anti-MDA5 dermatomyositis	
一	07/28		VS 杜威廷	
			2. Localized cutaneous argyria: a clinical mimicker of melanocytic lesion	
			VS 劉威廷	
二	07/29	16:00-17:00	※ 皮膚整外聯合病理討論會	
			(住院大樓二樓病理部會議室)【全科人員】	
			※ 住院醫師讀書會 : Fitzpatrick 9e Ch. 182, 183	
三	07/30		R1 李孟矜 (3F門診討論室)【Rs】	
			※ 值班主治醫師查房	
四	07/31			Answer for last week: spiradenoma