週	日期	時間	活動	Case of the week
一	07/28			A subcutaneous nodule on the right arm for 1 week.
二	07/29	08:00-08:30	※ 研究討論會 Compound heterozygous NTRK1 variants in a Taiwanese male with “milder” congenital insensitivity to pain with anhidrosis (CIPA): a case report and literature review R2 張藝瀚/VS 許釗凱(3F門診討論室)【全科人員】	
		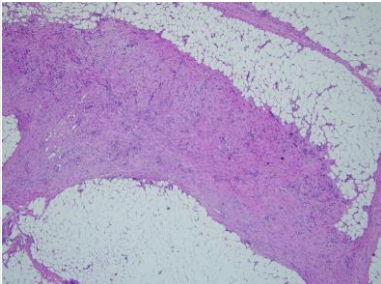 08:30-08:45	※ 臨床病例討論會 Localized cutaneous argyria: a clinical mimicker of melanocytic lesion R2 張藝瀚/VS 劉威廷 (3F門診討論室)【全科人員】	
		08:45-09:00	※ 出院病例討論會 R1 李孟鈴 (3F門診討論室)【全科人員】	
三	07/30	08:00-09:00	※ 住診教學 VS 楊朝鈞 (3F門診討論室)【Clerks, PGYs, Rs】	
		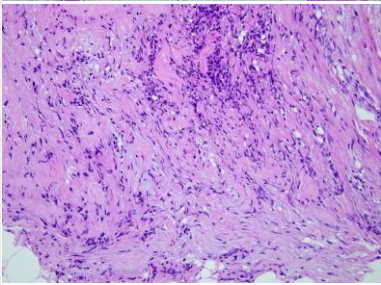 13:00-15:00	※ 臨床病理討論會 (括弧內為討論重點) 1. Skin, lower back, left, biopsy:Dermatofibrosarcoma protuberans. (The clinicopathology review of Dermatofibrosarcoma protuberans) /VS 朱家葆 2. Skin, buttock, left; excision:Compound melanocytic nevus (The clinicopathology review of Spitz nevus) /VS 劉威廷 3. Skin, leg, right; biopsy:Lichen amyloidosis. (The clinicopathology review of lichen amyloidosis) /R4 王瀚棠 4. Lip, low; biopsy with direct immunofluorescence: Vacuolar interface dermatitis. (The clinicopathology review of lichen planus of lip) /VS 李玉雲 5. Skin, chin; biopsy:Superficial granulomatous dermatitis. (The clinicopathology review of periorificial granulomatous dermatitis) /VS 林謙 6. Soft tissue, fourth finger, left; excision:Glomus tumor. (The clinicopathology review of glomous tumor) /VS 劉威廷	
四	07/31			
五	08/01	08:00-09:00	※ 住院醫師讀書會: Fitzpatrick 9e Ch. 184, 185 R2 鄭宇宸 (3F門診討論室)【Rs】	Answer for last week: trichilemmoma
六	08/02			
日	08/03		※ 值班主治醫師查房	

