| 週 | 日期    | 時間          | 活動                                                                                                                                                               | Case of the week                                                                                                                                                           |
|---|-------|-------------|------------------------------------------------------------------------------------------------------------------------------------------------------------------|----------------------------------------------------------------------------------------------------------------------------------------------------------------------------|
| 一 | 08/18 |             |                                                                                                                                                                  |                                                                                                                                                                            |
| 二 | 08/19 | 08:00-08:40 | ※ 外賓演講<br>感染科 VS 李佳雯 (3F門診討論室) 【全科人員】<br>愛滋病毒感染新知                                                                                                                |                                                                                         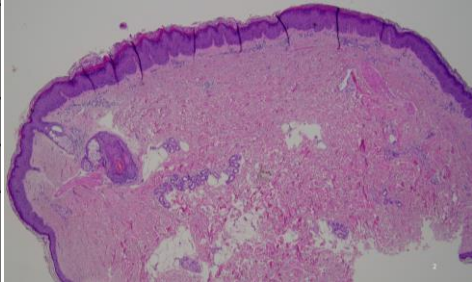 |
|   |       | 08:40-09:00 | ※ 出院討論會<br>R1 蘇宇昂 (3F門診討論室) 【全科人員】                                                                                                                               |                                                                                                                                                                            |
| 三 | 08/20 | 08:00-09:00 | ※ 住診教學<br>VS 許釗凱 (11B會議室) 【Clerks, PGYs, Rs】                                                                                                                     | 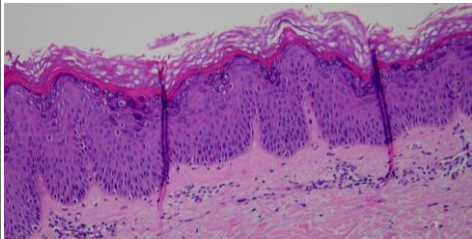 <br> 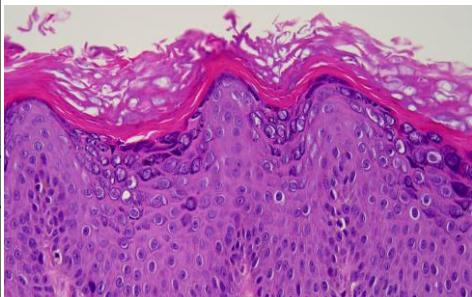 |
|   |       | 13:00-15:00 | ※ 臨床病理討論會<br>R2 李孟羚 / VS 李玉雲 (3F門診討論室) 【全科人員】                                                                                                                    |                                                                                                                                                                            |
|   |       |             | 1. Skin, nasal area, right, biopsy: Granulomatous inflammation.<br>( <a href="#">The clinicopathology review of demodicosis</a> ) IVS 朱家葆                        |                                                                                                                                                                            |
|   |       |             | 2. Skin, back, right, biopsy: Neutrophilic dermatosis.<br>( <a href="#">The clinicopathology review of bullous pyoderma gangrenosum</a> ) IVS 楊朝鈞                |                                                                                                                                                                            |
|   |       |             | 3. Skin, 2nd index, left, excision: Acquired digital fibrokeratoma.<br>( <a href="#">The clinicopathology review of acquired digital fibrokeratoma</a> ) IVS 廖怡貞 |                                                                                                                                                                            |
|   |       |             | 4. Skin, knee, left, biopsy: Granuloma annulare.<br>( <a href="#">The clinicopathology review of granuloma annulare</a> ) IVS 楊朝鈞                                |                                                                                                                                                                            |
| 四 | 08/21 | 08:00-08:10 | ※ NP衛教<br>NP 高鳳吟 / R2 鄭宇宸 (3F門診討論室) 【全科人員】                                                                                                                       |                                                                                       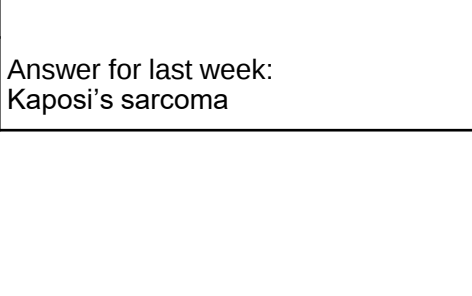 |
|   |       | 08:10-08:40 | ※ 外訓醫師報告<br>Y2 蔡劭宇 / VS 杜威廷 (3F門診討論室) 【全科人員】                                                                                                                     |                                                                                                                                                                            |
|   |       |             | EGFR-TKI induced paronychia: Latest evidence on evaluation & management                                                                                          |                                                                                                                                                                            |
| 五 | 08/22 | 08:00-09:00 | ※ 住院醫師讀書會: Fitzpatrick 9e Ch. 188, 189<br>R4 曾怡倫 (3F門診討論室) 【Rs】                                                                                                  |                                                                                                                                                                            |
| 六 | 08/23 |             | ※ 值班主治醫師查房                                                                                                                                                       | Answer for last week:<br>Kaposi's sarcoma                                                                                                                                  |
| 日 | 08/24 |             |                                                                                                                                                                  |                                                                                                                                                                            |