週	日期	時間	活動	Case of the week
一	08/25			
二	08/26	08:00-08:30	※ PGY報告 Y2 許筑淋 / VS 楊朝鈞 (3F門診討論室) 【全科人員】 When Hair Falls: Review of Telogen Effluvium	
		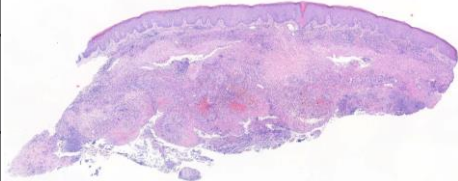 08:30-09:00	※ 研究討論會 R3 張藝瀚 / VS 許釗凱 (3F門診討論室) 【全科人員】 Compound heterozygous NTRK1 variants in a Taiwanese male with “milder” congenital insensitivity to pain with anhidrosis (CIPA): a case report and literature review	
三	08/27	08:00-09:00	※ 住診教學 VS 許釗凱 (11B會議室) 【Clerks, PGYs, Rs】	
		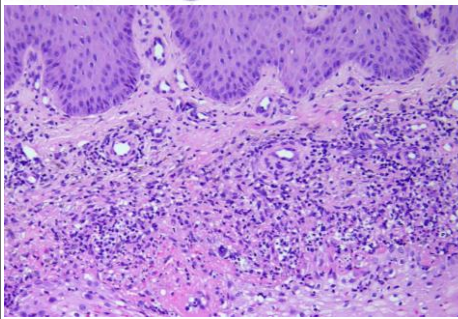 13:00-15:00	※ 臨床病理討論會 R2 李孟羚 / VS 李玉雲 (3F門診討論室) 【全科人員】	
			1. Skin, neck, left, biopsy: Compatible with Darier disease. (The clinicopathology review of Darier disease)	
			2. Skin, scalp, biopsy: Basaloid follicular hamartoma. (The clinicopathology review of basaloid follicular hamartoma)	
			3. Skin, temple, right, biopsy: Unusual solar keratosis with pemphigus vulgaris-like features. (The clinicopathology review of unusual acantholytic solar keratosis)	
			4. Skin, thigh area, left; biopsy: Dermatophytosis, compatible with tinea corporis. (The clinicopathology review of dermatophytosis)	
四	08/28	08:00-08:10	※ NP衛教 NP 高鳳吟 / R2 鄭宇宸 (3F門診討論室) 【全科人員】	
		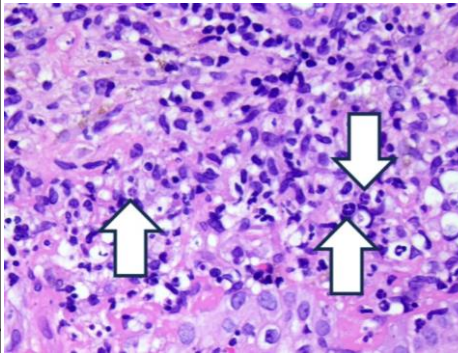 08:10-08:40	※ 臨床討論會 R1 張皓雲 / VS 朱家葆 (3F門診討論室) 【全科人員】	
			1. Targetoid Rash in an Infant: A case of suspected acute hemorrhagic edema of infancy	
			2. Blistering distal dactylitis: a manifestation of group a beta-hemolytic streptococcal infection	
		08:40-09:00	※ 出院討論會 R1 蘇宇昂 (3F門診討論室) 【全科人員】	
五	08/29	08:00-09:00	※ 住院醫師讀書會 : Fitzpatrick 9e Ch. 190 R3 侯秉宸 (3F門診討論室) 【Rs】	
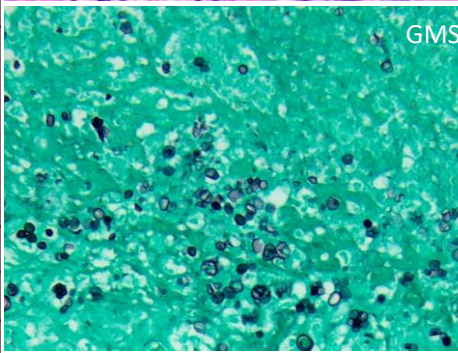

六	08/30			
日	08/31		※ 值班主治醫師查房	

Answer for last week: Verruca plana