2025 Weekly Schedule of NCKUH Dermatology Department				R4 曾怡倫 / VS 楊朝鈞
週	日期	時間	活動	Case of the week
一	09/15			A 61 y/o female with a papule over left nipple for unknown duration.
二	09/16	08:00-08:30	※ 研究討論會 R3 侯秉宸 (3F門診討論室)【全科人員】 Coexistence of epidermolysis bullosa pruriginosa and localized cutaneous amyloidosis /VS 許釗凱	
		08:30-09:00	※ 出院病例討論會 R1 張皓雲 (3F門診討論室)【全科人員】	 
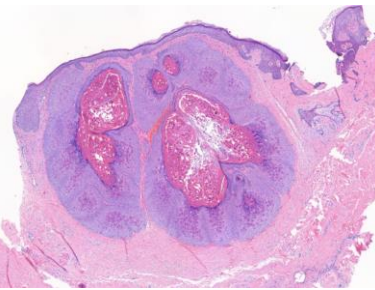

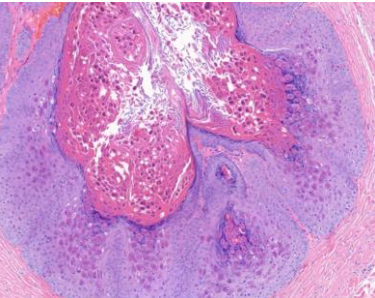

三	09/17	08:00-09:00	※ 住診教學 VS 趙曉秋 (3F門診討論室)【Clerks, PGYs, Rs】	
		13:00-15:00	※ 臨床病理討論會 (括弧內為討論重點) R2 鄭宇宸 / VS 李玉雲 (3F門診討論室)【全科人員】	
			1. Skin, chest; biopsy: Increased melanophages in the upper dermis. (The clinicopathology review of post-inflammatory hyperpigmentation vs ashy dermatosis) /VS 朱家葆	
			2. Skin, parietal scalp, left, biopsy: In faovr of alopecia areata with mucin deposition (The clinicopathology review of alopecia areata) /VS 許明隆	
			3. Skin, upper back, left, biopsy: Mild psoriasiform dermatitis with superficial perivascular lymphocytic infiltrate. (The clinicopathology review of erythema annulare centrifugum) /VS 林謙	
			4. Skin, lower leg, right; biopsy: Subcutaneous perivascular (arteriole) lymphocytic infiltration. (The clinicopathology review of lymphocytic thrombophilic arteritis) /VS 楊朝鈞	
四	09/18	08:00-08:10	※ NP 衛教 紫外線衛教單 NP王愛怡 (3F門診討論室)【全科人員】	
		08:10-09:00	※ 期刊討論會 R1 蘇宇昂 /VS 許釗凱 Identification of distinct epitopes in dipeptidyl peptidase-4 inhibitor-associated bullous pemphigoid (Sci Adv. 2025 Aug;11(31):eadv9423.)	
五	09/19	08:00-09:00	※ 住院醫師讀書會: Fitzpatrick 9e Ch. 191 R3 張藝瀚 (3F門診討論室)【Rs】	Answer for last week: erythema induratum
六	09/20			
日	09/21		※ 值班主治醫師查房	