週	日期	時間	活動	Case of the week
一	09/22			A 36 y/o female with asymptomatic erythematous to violaceous macules on the lower legs for 3 months
二	09/23	08:00-09:00	※ 內科部演講 (醫學院二樓漢民講堂)【全科人員】 Global Travellers as Sentinels: Emerging Sexually Transmitted Infections Prof.Caumes	  
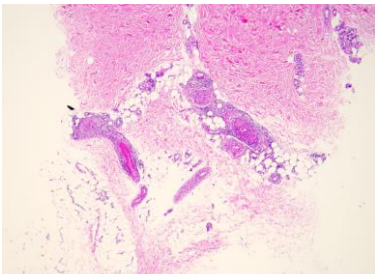

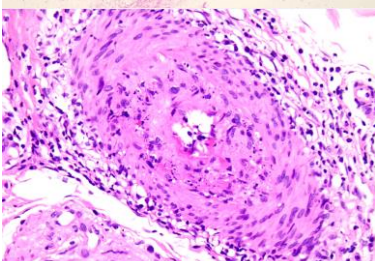

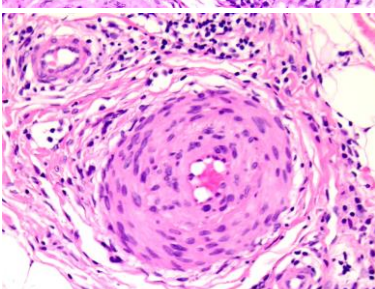

三	09/24	08:00-09:00	※ 住診教學 VS 趙曉秋 (3F門診討論室)【Clerks, PGYs, Rs】	
		13:00-15:00	※ 臨床病理討論會 (括弧內為討論重點) R2 鄭宇宸 / VS 李玉雲 (3F門診討論室)【全科人員】 1. Skin, toe, right, biopsy:Compatible with bullous pemphigoid. (The clinicopathology review of bullous pemphigoid with scabies) /VS 李玉雲 2. Skin, flank, left; biopsy: Suggestive of miliaria (The clinicopathology review of miliaria) /R3 侯秉宸 3. Skin, vertex scalp, biopsy: Compatible with scarring alopecia (The clinicopathology review of scarring alopecia) /R3 侯秉宸 4. Skin, sole, left, biopsy:Hypertrophic scar (clinicopathology review of plantar keloid vs hypertrophie scar) /VS 許釗凱 5. Skin, face, left, biopsy:Discoid lupus erythematosus. (The clinicopathology review of discoid lupus erythematosus) /VS 楊朝鈞 6. Skin, upper arm, left; biopsy:Degenerated or necrotic keratinocytes. (The clinicopathology review of paederus dermatitis) /R4 曾怡倫	
四	09/25	08:00-09:00	※全院CPC (醫學院第四講堂)【全科人員】	
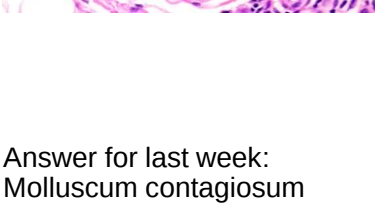

五	09/26	08:00-09:00	※ 住院醫師讀書會: Fitzpatrick 9e Ch. 192,193 R2 李孟鈴 (3F門診討論室)【Rs】	
六	09/27			
日	09/28		※ 值班主治醫師查房	
				Answer for last week: Molluscum contagiosum