週	日期	時間	活動	Case of the week
一	10/13	08:30-09:00	※ 小科會	A 30-year-old male presented with an ovoid whitish hyperkeratotic papule on the glans penis for unknown duration. 
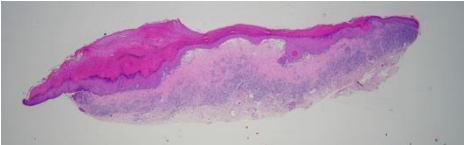

二	10/14	08:00-08:30	※ 臨床討論會 R1 張皓雲 (3F門診討論室) 【全科人員】 1. Overview of a case of localized cutaneous argyria /VS 劉威廷 2. Symmetrical drug-related intertriginous and flexural exanthema (SDRIFE) with bullous presentation /VS 劉威廷	
		08:30-09:00	※ 出院討論會 R1 蘇宇昂 (3F門診討論室) 【全科人員】	
三	10/15	08:00-09:00	※ 住診教學 VS 王德華 (11B會議室) 【Clerks, PGYs, Rs】 ※ 臨床病理討論會 R2 李孟羚 / VS 李玉雲 (3F門診討論室) 【全科人員】	
		13:00-15:00	1. Lip, lower, excision: Adenocarcinoma, metastasis. (The clinicopathology review of pancreatic cancer metastases to the oral cavity) /VS 王德華 2. Skin, forearm, right, biopsy: Vacuolar interface dermatitis. (The clinicopathology review of the differential diagnosis of erythema multiform and SJS/TEN) /VS 王德華 3. Skin, right submandibular area, biopsy: Consistent with nodular fasciitis. (The clinicopathology review of nodular fasciitis) /VS 許明隆 4. Skin, pubic, left; biopsy: Extramammary Paget's disease. (The clinicopathology review of EMPD) /VS 趙曉秋 5. Skin, popliteal fossa, left, biopsy: In favor of reactive perforating collagenosis. (The clinicopathology review of reactive perforating collagenosis) /VS 杜威廷 6. Skin, axillae, left, biopsy: Compatible with Hailey-Hailey disease. (The clinicopathology review of Hailey-Hailey disease) /VS 葉芮妤	 
			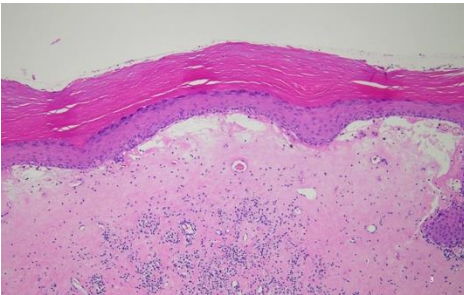 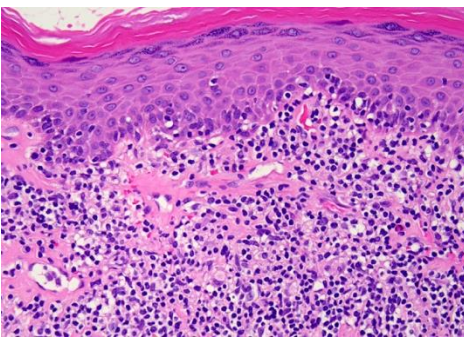 17:30-18:30 ※ 科部會議	
			※ PGY seminar Y2 林淳鈺 / VS 劉威廷 (3F門診討論室) 【全科人員】 Inadequate, but free lateral margin was not associated worse survival outcome in acral melanoma: a retrospective cohort study	
		08:00-09:00	※ 住院醫師讀書會: Fitzpatrick 9e Ch. 195 R1 蘇宇昂 (3F門診討論室) 【Rs】	Answer for last week: Porokeratotic eccrine ostial and dermal duct naevus (PEODDN)
六	10/18		※ 值班主治醫師查房	
日	10/19			