週	日期	時間	活動	Case of the week
一	10/20			
二	10/21	08:00-08:30	※ 臨床討論會 R1 張皓雲 (3F門診討論室) 【全科人員】 1. Differentiation Between Rupoid Psoriasis and Rupoid Syphilis /VS 杜威廷 2. Review of Tofacitinib Therapy in Children with Alopecia Areata /VS 楊朝鈞	
		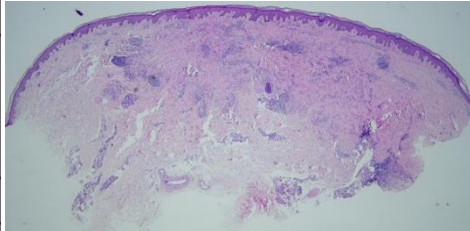 08:30-09:00	※ 出院討論會 R1 蘇宇昂 (3F門診討論室) 【全科人員】	
三	10/22	08:00-09:00	※ 住診教學 VS 王德華 (11B會議室) 【Clerks, PGYs, Rs】	 
		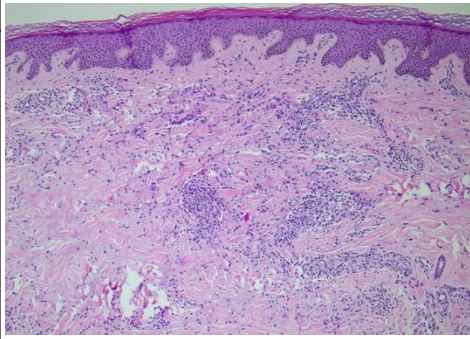 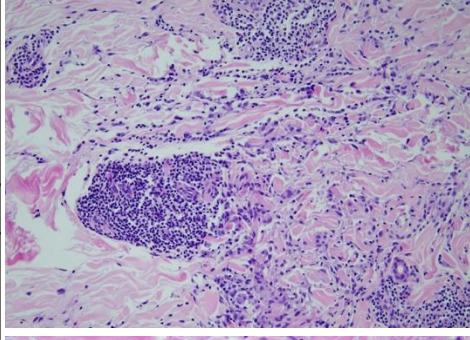 13:00-15:00	※ 臨床病理討論會 R2 李孟矜 / VS 李玉雲 (3F門診討論室) 【全科人員】 1. Skin, mandibular angle, left, excision: Pseudofolliculitis barbae. (The clinicopathology review of pseudofolliculitis barbae) /VS 林謙 2. Skin, left flank; biopsy: Compatible with pustular psoriasis. (The clinicopathology review of the differential diagnosis of generalized pustular psoriasis) /VS 劉威廷 3. Skin, vertex, biopsy: In favor of adenoid basal cell carcinoma. (The clinicopathology review of adenoid basal cell carcinoma) /VS 杜威廷 4. Skin, 2nd toe, left, reconstruction: Epidermal keratinous cyst. (The clinicopathology review of subungual epidermoid inclusion cyst) /VS 杜威廷 5. Skin, face, left, biopsy: Vacuolar interface dermatitis. (The clinicopathology review of dermatomyositis) /VS 杜威廷 6. Skin, forearm, left, biopsy: Compatible with Verruca plana. (The clinicopathology review of tattoo-associated skin reaction) /VS 劉威廷	
四	10/23	08:00-08:10	※ NP衛教 NP 高鳳吟 / R1 蘇宇昂 (3F門診討論室) 【全科人員】	
		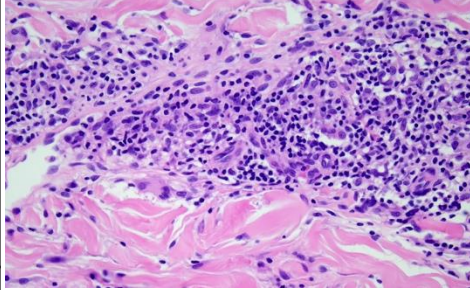 08:10-09:00	※ 年會預報 (口頭報告每人6分鐘) (3F門診討論室) 【全科人員】 Autosomal Recessive Woolly Hair/Hypotrichosis with Novel Compound Heterozygous LIPH Mutations and Good Response to Minoxidil Treatment /Y2 許筑淋 Pembrolizumab-induced eruptive and inflamed benign keratosis: a case report /R1 張皓雲 Pancreatic Panniculitis: The Clinicopathologic Findings of a Taiwanese Case Series /R1 蘇宇昂 Successful Limb Salvage in Extensive Pyoderma Gangrenosum of the Right Lower Limb: A Case Report /R2 李孟矜 Identification of a Novel Heterozygous Hypomorphic MPO Variant in a Patient with Impetigo Herpetiformis /R2 鄭宇宸	
五	10/24	08:00-09:00	光復節補假一天	Answer for last week: Lichen sclerosus et atrophicus with atypical lymphocytic infiltrate
六	10/25		※ 值班主治醫師查房	
日	10/26			