	日期	時間	活動	Case of the week
一	11/17	08:00-08:50	※皮美外醫師讀書會 Dermatologic surgery: Ch 1 surgical anatomy	A 30 y/o female with a nodule over umbilicus, peri-menstrual swelling/induration for several months. 
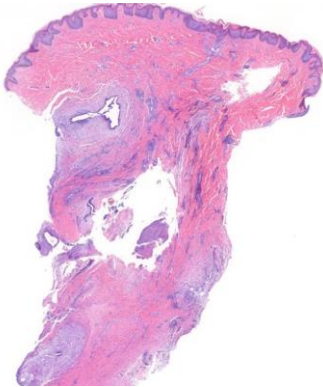

二	11/18	08:00-08:30	※ 臨床病例討論會 1. Retiform Purpura: Clinical Approach and Differential Diagnosis 2. A Case of Congenital Cutaneous Candidiasis in a Preterm Infant	
		08:30-09:00	※ 出院病例討論會	
三	11/19	08:00-09:00	※住院醫師讀書會 Fitzpatrick 9e Ch. 199	
		13:30-15:00	※ 臨床病理討論會 (括弧內為討論重點) 1. Skin, abdomen, left; biopsy: Full-thickness epidermal necrosis, compatible with unusual TEN-like drug eruption (The clinicopathology review of enfortumab vedotin-induced TEN-like drug eruption) 2. Skin, neck, left, excision: Hydroacanthoma simplex with seborrheic keratosis. (The clinicopathology review of hydroacanthoma simplex) 3. Skin, upper lip, right, shave biopsy: Trichoepithelioma.. (The clinicopathology review of Brooke-Spiegler syndrome) 4. Skin, groin, right; biopsy: Compatible with Hailey-Hailey disease (benign familial chronic pemphigus (The clinicopathology review of Hailey-Hailey disease) 5. Skin, great toe, left, excision: Acquired digital fibrokeratoma.. (The clinicopathology review of acquired digital fibrokeratoma) 6. Skin, chin, right; excision: Arteriovenous malformation (The clinicopathology review of extracranial arteriovenous malformation)	
四	11/20	08:00-08:30	※ PGY seminar Topical Chlorin e6 (Ce6)-based Photodynamic Therapy in Patients with Extramammary Paget Disease (EMPD)	
		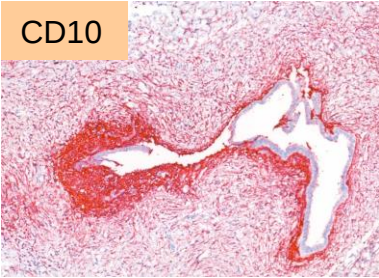 08:30-09:00	※ PGY seminar Pyoderma Gangrenosum and Its Mimickers: Analysis of the NCKUH Cohort and the TriNetX Global Database	
五	11/21	08:00-09:00	※住診教學	Answer for last week: Subcutaneous Sweet syndrome
六	11/22			
日	11/23		※ 值班主治醫師查房	