週	日期	時間	活動	Case of the week	
一	12/22	08:00-08:50	※ 皮美外讀書會: Dermatologic Surgery Ch.22-25 VS 劉威廷 (線上) 【皮美外受訓醫師】		
		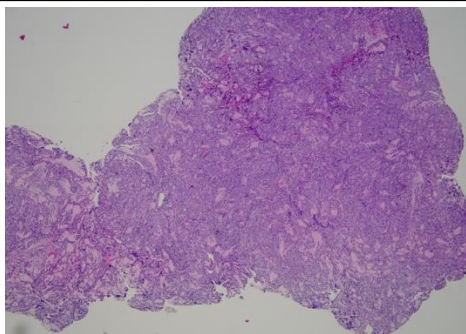 12:00-13:00	※ 皮膚癌症團隊會議 (3F門診討論室) 【皮膚癌團隊成員】		
二	12/23		※ 臨床討論會 R1 張皓雲 (3F門診討論室) 【全科人員】		
		08:00-08:30	1. Bilateral Temporal Arteritis: From Symptoms to Diagnosis and Treatment /VS 楊朝鈞 2. Piezogenic Pedal Papules: A Benign but Underrecognized Condition /VS 林謙		
		08:30-09:00	※ 出院討論會 R1 蘇宇昂 (3F門診討論室) 【全科人員】		
三	12/24	08:00-09:00	※ 住診教學 VS 杜威廷 (11B會議室) 【Clerks, PGYs, Rs】		 
		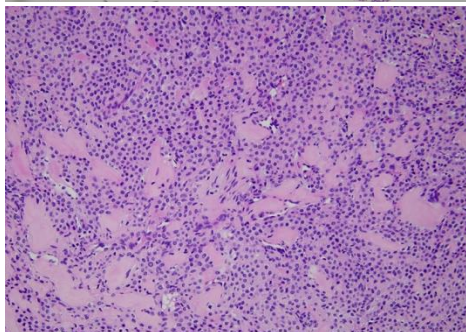 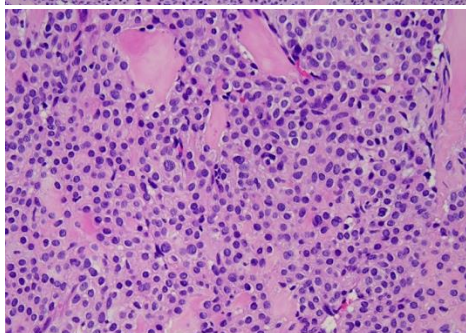 13:00-15:00	※ 臨床病理討論會 R2 李孟鈴 /VS 李玉雲 (3F門診討論室) 【全科人員】		
			1. Skin, frontal scalp, biopsy: Peri-infundibular fibrosis and follicular destruction. (The clinicopathology review of frontal fibrosing alopecia) /VS 林謙		
			2. Skin, inner thigh, left, biopsy: Superficial perivascular dermatitis. (The clinicopathology review of urticarial dermatitis) /VS 杜威廷		
			3. Skin, ear, left, biopsy: Consistent with chondrodermatitis nodularis with an infundibular cyst. (The clinicopathology review of chondrodermatitis nodularis) /VS 林謙		
			4. Skin, thigh, right; biopsy: Vacuolar interface dermatitis, consistent with drug eruption. (The clinicopathology review of cutaneous toxicities caused by Lenvatinib) /VS 王德華		
			5. Skin, dorsal foot, right; biopsy: Fungal infection, probably phaeohyphomycosis. (The clinicopathology review of phaeohyphomycosis) /R3 侯秉宸		
	6. Nail, thumb, right, cut biopsy: Onychomycosis. (The clinicopathology review of nail changes of autoimmune bullous diseases) /VS 李玉雲				
四	12/25		行憲紀念日放假一天		
五	12/26	08:00-09:00	※ 住院醫師讀書會: Fitzpatrick 9e Ch.11 、 16 R1 蘇宇昂 (3F門診討論室) 【Rs】		
六	12/27		※ 值班主治醫師查房	Answer for last week: Clear cell acanthoma	
日	12/28				