週	日期	時間	活動	Case of the week
一	12/29	08:00-09:00	※ 外賓演講 Eureka: The joys of being a physician scientist in dermatology Prof. Sam Hwang (3F門診討論室)【全科人員】	
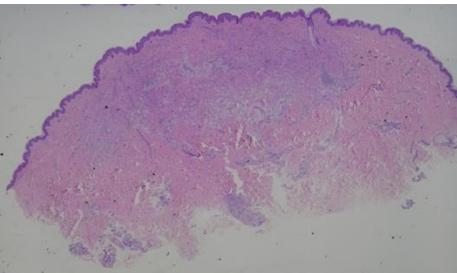

二	12/30	08:00-09:00	※ 研究討論會 漢生病 UCSF交換心得分享 (3F門診討論室)【全科人員】	VS 趙曉秋 R3 侯秉宸
三	12/31	08:00-09:00	※ 住診教學 VS 杜威廷 (11B會議室)【Clerks, PGYs, Rs】	
		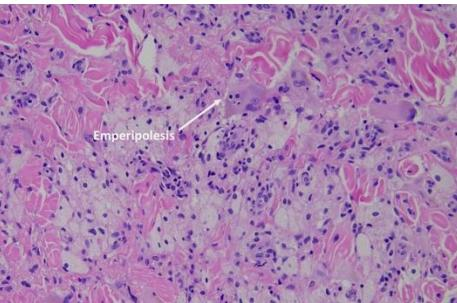 13:00-15:00	※ 臨床病理討論會 R2 李孟羚 / VS 李玉雲 (3F門診討論室)【全科人員】 1. Soft tissue, ear, left; excision: Rippled pattern sebaceoma (sebaceous epithelioma). (The clinicopathology review of sebaceoma) 2. Skin, calf, right lateral; biopsy: Neutrophilic dermatosis. (The clinicopathology review of leukocytoclastic vasculitis with eosinophilia) 3. Skin, left arm, biopsy: Vacuolar interface dermatitis with intraepidermal vesicle formation. (The clinicopathology review of vesiculobullous eruption caused by enfortumab vedotin) 4. Soft tissue, 3rd finger, right, reconstruction: Compatible with digital myxoid cyst. (The clinicopathology review of digital myxoid cyst) 5. Skin, chest, right, biopsy: Acute generalized exanthematous pustulosis. (The clinicopathology review of AGEP vs. GPP) 6. Skin, temporal area, right, biopsy: Squamous cell carcinoma, well differentiated. (The clinicopathology review of clear cell SCC)	/VS 趙曉秋 /R4 曾怡倫 /VS 杜威廷 /VS 杜威廷 /VS 趙曉秋 /VS 許劍凱
四	01/01		元旦放假一天	
五	01/02	08:00-09:00	※ 住院醫師讀書會: Fitzpatrick 9e Ch.12 R1 張皓雲 (3F門診討論室)【Rs】	
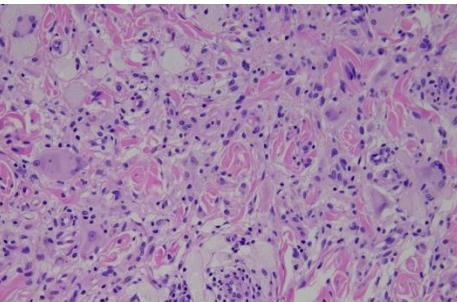

六	01/03			
日	01/04		※ 值班主治醫師查房	CD68 (+), FXIIIa (+) Answer for last week: Glomus tumor