週	日期	時間	活動	Case of the week			
一	01/05	08:30-09:00	※ 小科會 (3F門診討論室)【Rs】	A 91 y/o male with rapidly enlarged 5 x 5 cm elevated erythematous plaque with central necrosis over right temporal area for 3 months.   			
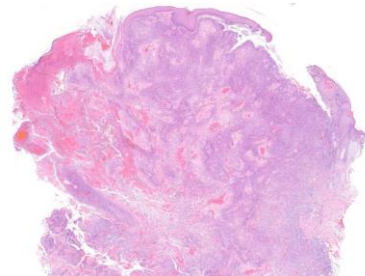

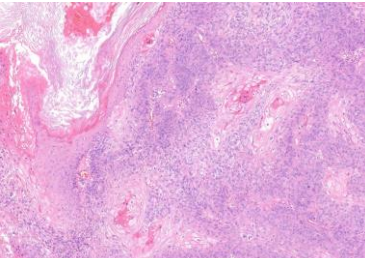

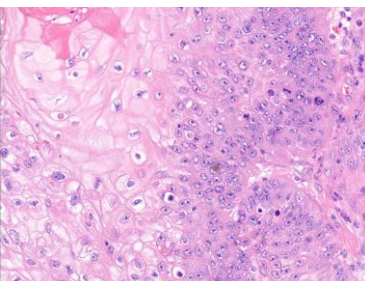

二	01/06	08:00-08:30	※ 臨床病例討論會 R1張皓雲(3F門診討論室)【全科人員】 1. Piezogenic Pedal Papules: A Benign but Underrecognized Condition /VS 林謙 2. A case of premenstrual acne treated with spironolactone /F 王瀚棠				
		08:30-09:00	※ 出院病例討論會 R1 蘇宇昂 (3F門診討論室)【全科人員】				
三	01/07	08:00-09:00	※ 住診教學 VS 林謙 (3F門診討論室)【Clerks, PGYs, Rs】				
		13:00-15:00	※ 臨床病理討論會 (括弧內為討論重點) R2 鄭宇宸 / VS 李玉雲 (3F門診討論室)【全科人員】 1. Skin, axilla, right, excision: Dilated duct with papillary hyperplasia. (The clinicopathology review of syringocystadenoma papilliferum vs. hidradenoma papilliferum vs. nipple adenoma) /VS許釗凱 2. Skin, neck, right; biopsy:Metastatic adenocarcinoma of lung origin (The clinicopathology review of metastatic adenocarcinoma of lung origin) /VS趙曉秋 3. Soft tissue, left flank, tumor excision:In favor of angioleiomyoma (The clinicopathology review of angioleiomyoma) /VS劉威廷 4. Skin, back; biopsy:Favor chemotherapy-induced skin reaction (The clinicopathology review of methotrexate-induced cutaneous eruption) /VS葉芮姘 5. Skin, buttock, left; excision:Verrucous epithelial hyperplasia with dermal vascular proliferation, possibly purigiform angiomatosis.(The clinicopathology review of purigiform angiomatosis) /VS王德華 6. Skin, big toe, left, excision:Compatible with acral fibromyxoma. (The clinicopathology review of acral fibromyxoma) /VS杜威廷				
			18:30-20:00		※ 忘年會 (水鳥和洋創作料理)【全科人員】		
			四		01/08	08:00-09:00	※ 全院CPC (醫學院第四講堂)【全科人員】
			五		01/09	08:00-09:00	※ 住院醫師讀書會: Fitzpatrick 9e Ch.14 R4 賴奕慈 (3F門診討論室)【Rs】
			六		01/10		※ 值班主治醫師查房
日	01/11						
				Answer for last week: Lipidized xanthogranuloma			