週	日期	時間	活動	Case of the week
一	01/26			A 57 y/o male with one crusted papule over left paranasal area without symptom for 1+ year
二	01/27	08:00-09:00	※ 研究討論會 UCSF交換心得分享 R3 侯秉宸 (3F門診討論室) 【全科人員】	
三	01/28	08:00-09:00	※ 住診教學 VS 林謙 (3F門診討論室) 【Clerks, PGYs, Rs】	  
		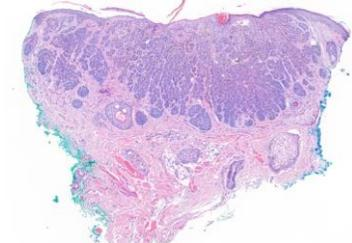 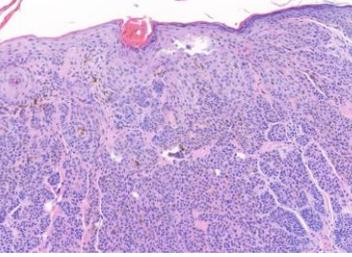 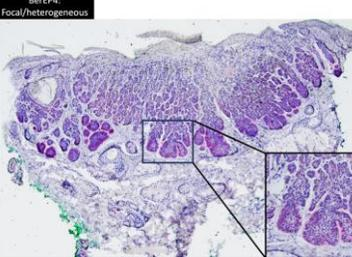 13:00-15:00	※ 臨床病理討論會 (括弧內為討論重點) R2 鄭宇宸 / VS 李玉雲 (3F門診討論室) 【全科人員】	
			1. Skin, nasal ala, left, biopsy: Dermal melanocytosis. (The clinicopathology review of Dermal melanocytosis) /F王瀚棠	
			2. Skin, scalp, biopsy:Proliferating trichilemmal tumor (The clinicopathology review of Proliferating trichilemmal cyst) /VS杜威廷	
			3. Skin, forearm, right, biopsy:Inflamed solar keratosis with probably chemotherapy related reaction (The clinicopathology review of Chemotherapy-induced inflammation of actinic keratoses) /F葉芮苡	
			4. Skin, inguinal area, right; biopsy: Pagetoid Bowen's disease (The clinicopathology review of Pagetoid Bowen's disease and chronic arsenism) /VS 趙曉秋	
		5. Skin, leg, right, biopsy:Diffuse large B-cell lymphoma.(The clinicopathology review of Diffuse large B-cell lymphoma) /VS 趙曉秋		
		6. Skin, temporal scalp, left, punch biopsy:Compatible with female pattern hair loss (The clinicopathology review of Female pattern hair loss in men) /VS楊朝鈞		
四	01/29	08:00-08:30	※ PGY seminar Review of post surgical pyoderma gangrenous PGY2呂秉豪/VS林謙 (3F門診討論室) 【全科人員】	
		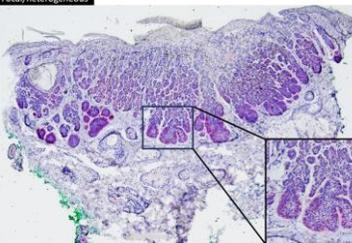 08:30-09:00	※ 外訓醫師報告 慈濟家醫 R2高士淵/VS 杜威廷 (3F門診討論室) 【全科人員】 Association of Higher Levels of High-Sensitivity C-Reactive Protein With Future Development of Psoriatic Arthritis in Psoriasis: A Prospective Cohort Study Lihi Eder et al. Arthritis Care Res (Hoboken). 2025 Nov.	
五	01/30	08:00-09:00	※ 住院醫師讀書會: Fitzpatrick 9e Ch.18 R3 張藝瀚 (3F門診討論室) 【Rs】	Answer for last week: phaeohyphomycosis
六	01/31			
			※ 值班主治醫師查房	
日	02/01			