週	日期	時間	活動	Case of the week
一	06/15	08:00-09:00	※ 皮美外讀書會 暫停一次	A 30 y/o male with multiple asymptomatic flesh-colored follicular papules on the face, neck, nape and ears for 3 months
		12:00-13:00	※ 皮膚癌團隊會議 (3F門診討論室) 【皮膚癌團隊成員】	
二	06/16	08:00-08:30	※ 期刊討論會 R3 張藝瀚 / VS 許釗凱 (3F門診討論室) 【全科人員】 Cellular stress-induced eccrine gland dysfunction as a potential mechanism in acquired idiopathic generalized anhidrosis (J Invest Dermatol. 2026 Apr 1:S0022-202X(26)01011-0.)	
		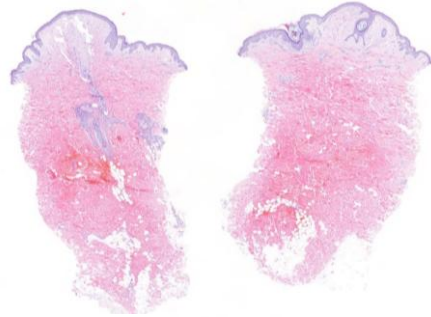 08:30-09:00	※ 期刊討論會 R2 鄭宇宸 / VS 許釗凱 (3F門診討論室) 【全科人員】 Clinicopathological and immunological features of Rowell syndrome: A retrospective cohort study (Br J Dermatol. 2026 Apr 10:ljag132.)	
三	06/17	08:00-09:00	※ 住診教學 VS 趙曉秋 (3F門診討論室) 【Clerks, PGYs, Rs】	
		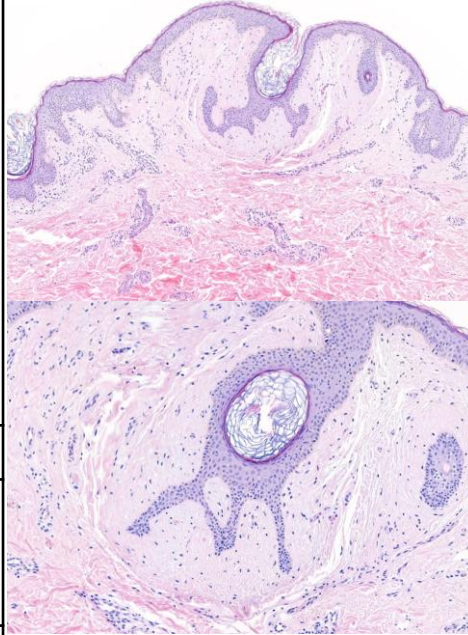 13:00-15:00	※ 臨床病理討論會 R1 張皓雲 / VS 李玉雲 (3F門診討論室) 【全科人員】	
			1. Soft tissue, thumb matrix, right, excision: glomus tumor. (The clinicopathology review of glomus tumor)	
			2. Skin, right breast; biopsy: carcinoma involvement. (The clinicopathology review of breast cancer cutaneous metastasis)	
			3. Skin, frontal scalp, left; biopsy: basosquamous carcinoma. (The clinicopathology review of basosquamous carcinoma)	
			4. Skin, thigh, right, biopsy: perivascular dermatitis. (The clinicopathology review of evanescent rash of adult-onset Still's disease)	
四	06/18	08:00-08:40	5. Skin, 3rd finger, right, biopsy: superficial perivascular dermatitis. (The clinicopathology review of dermatomyositis)	Answer for last week: Leprosy
			6. Skin, sole, left, biopsy: Kaposi sarcoma. (The clinicopathology review of Kaposi sarcoma)	
		08:40-09:00	※ 科會 (線上) 【VS, CR】	
			※ 臨床討論會 R2 鄭宇宸 (3F門診討論室) 【全科人員】 Annular erythema of Sjögren syndrome / VS 杜威廷 Palmoplantar keratoderma with reported homozygous TAT mutation / VS 杜威廷	
五	06/19		※ 值班主治醫師查房	
六	06/20			
日	06/21			

端午連假