週	日期	時間	活動	Case of the week
一	06/22	08:00-09:00	※ 皮美外讀書會 暫停一次	A 44 y/o female with multiple beaded orange to flesh-colored nodules and plaques over the bilateral pretibial areas for more than 6 months 
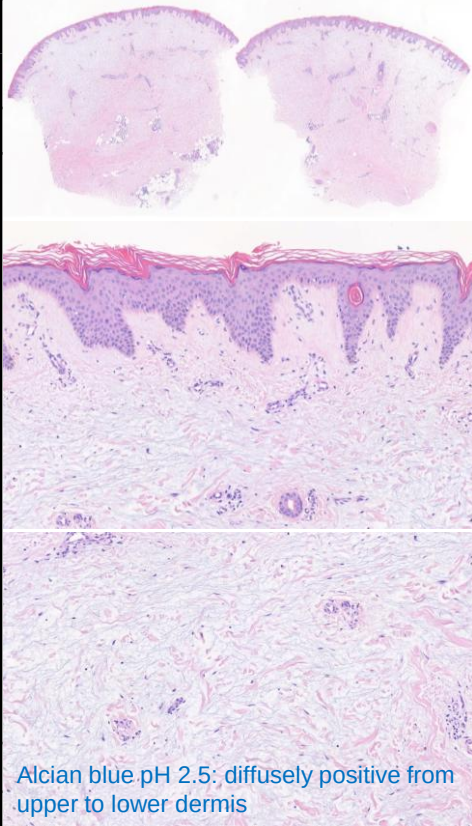

二	06/23	08:00-08:30	※ PGY seminar PGY1 蔡侑霖 / VS 林謙 (3F門診討論室) 【全科人員】 Management strategies and clinical outcomes of DRESS syndrome	
		08:30-09:00	※ 外訓醫師報告 家醫科 R2 楊敏嘉 / VS 林謙 (3F門診討論室) 【全科人員】 Non-pharmacological prevention and management of atopic dermatitis	
三	06/24	08:00-09:00	※ 住診教學 VS 趙曉秋 (3F門診討論室) 【Clerks, PGYs, Rs】	
		13:00-15:00	※ 臨床病理討論會 R1 張皓雲 / VS 李玉雲 (3F門診討論室) 【全科人員】	
			1. Eyelid, left lower; biopsy: chalazion. (The clinicopathology review of chalazion)	
			2. Skin, vertex; biopsy: consistent with trichotillomania. (The clinicopathology review of trichotillomania)	
			3. Skin, foot, dorsal, right, biopsy: compatible with pigmented purpuric dermatosis. (The clinicopathology review of lichenoid pigmented purpuric dermatosis (Gougerot-Blum syndrome))	
			4. Skin, arm, right, excision: dermatofibroma. (The clinicopathology review of aneurysmal dermatofibroma)	
四	06/25	08:00-09:00	5. Skin, dorsal foot, right; biopsy: consistent with hidroacanthoma simplex. (The clinicopathology review of hidroacanthoma simplex)	Alcian blue pH 2.5: diffusely positive from upper to lower dermis Answer for last week: Fibrofolliculoma
			6. Skin, palm, right; biopsy: perivascular lymphohistiocytic infiltration with mucin deposition. (The clinicopathology review of cutaneous involvement in systemic lupus erythematosus)	
			※ 全院CPC (醫學院第四講堂) 【全科人員】	
五	06/26	08:00-09:00	※ 住院醫師讀書會: Fitzpatrick 9e Ch. 44, 46 R3 侯秉宸 (3F門診討論室) 【Rs】	
六	06/27		※ 值班主治醫師查房	
日	06/28			