週	日期	時間	活動	Case of the week
一	07/27	08:30-09:00	※ 皮外讀書會 Approach to Gluteal Defect Reconstruction VS 劉威廷 (線上) 【皮美外受訓醫師 + Rs】	A 28 y/o female with numerous erythematous papules over the perioral area for 9 months
二	07/28	08:00-08:30	※ Research seminar Telogen Effluvium VS 楊朝鈞 (3F門診討論室) 【全科人員】	
		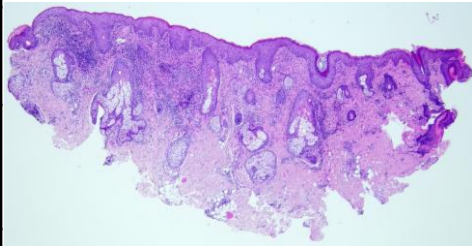 08:30-09:00	※ Research seminar The Clinicopathologic Spectrum of Pancreatic Panniculitis: Clinical Features, Histopathologic Patterns, and Disease Course R1 蘇宇昂 / VS 李玉雲 (3F門診討論室) 【全科人員】	
三	07/29	08:00-09:00	※ 住診教學 VS 王德華 (3F門診討論室) 【Clerks, PGYs, Rs】	
		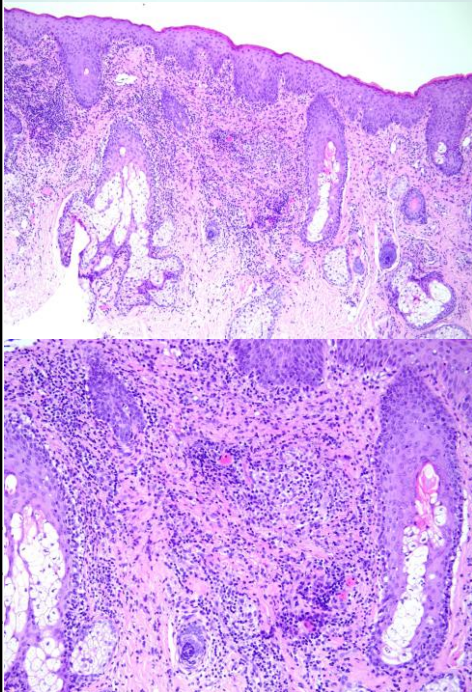 13:00-15:00	※ 臨床病理討論會 R1 蘇宇昂 / VS 李玉雲 (3F門診討論室) 【全科人員】	
			1. Skin, left hand, biopsy: compatible with granuloma annulare. (The clinicopathology review of granuloma annulare) /VS 趙曉秋	
			2. Skin, right neck, biopsy: eosinophilic pustular folliculitis. (The clinicopathology review of Ofuji's disease) /VS 王瀚棠	
			3. Skin, pubic area, excision: blue nevus. (The clinicopathology review of blue nevus) /VS 趙曉秋	
			4. Skin, right thigh, biopsy: cutaneous CD30+ T-cell lymphoproliferative disorder. (The clinicopathology review of cutaneous CD30+ T-cell lymphoproliferative disorder) /VS 趙曉秋	
四	07/30		5. Soft tissue, right middle finger, excision: glomus tumor. (The clinicopathology review of glomus tumor) /VS 劉威廷	
			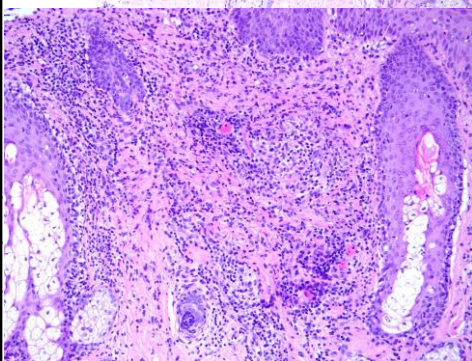 6. Skin, right upper back, biopsy: vacuolar interface dermatitis. (The clinicopathology review of erythema multiforme) /VS 王瀚棠	
五	07/31	08:00-09:00	※ 住院醫師讀書會: Fitzpatrick 9e Ch. 52 & 53 R1 蘇宇昂 (3F門診討論室) 【Rs】	
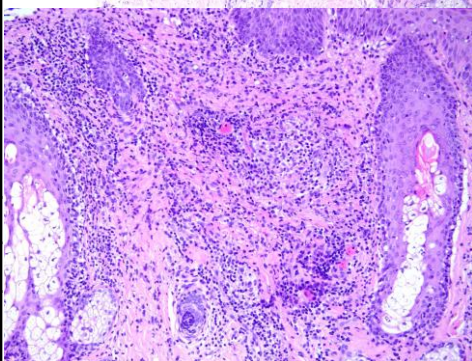

六	08/01			
日	08/02		※ 值班主治醫師查房	
				Answer for last week: Lymphangioma