週	日期	時間	活動	Case of the week
一	08/17	08:45-09:00	※ 皮美外讀書會 每週手術個案討論 VS 劉威廷 (3F門診討論室) 【Rs】	A 49 y/o male with a painful flesh-colored papule on the right dorsal foot for months 
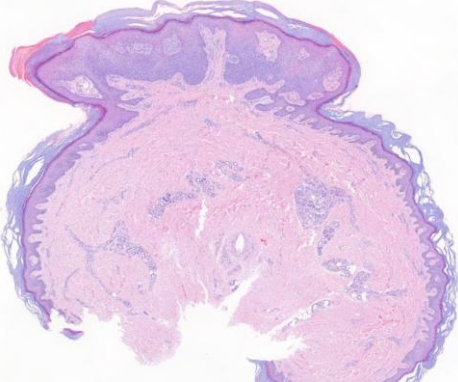

二	08/18		※ 臨床討論會 R1 林淳鈺 (3F門診討論室) 【全科人員】	
		08:00-08:30	1. Annular Facial Rash in an Infant Revealing Maternal Autoimmunity /VS 劉威廷 2. A Preterm Neonate with Generalized Pustular Eruptions at Birth /VS 劉威廷	
		08:30-09:00	※ 出院討論會 R1 陳宥任 (3F門診討論室) 【全科人員】	
三	08/19	08:00-09:00	※ 住院醫師讀書會 Fitzpatrick 9e Ch. 57-59 R4 張藝瀚 (3F門診討論室) 【Rs】	
		12:30-13:00	※ 許明隆醫師活到老學到老快樂人生分享三三會 VS 許明隆 (3F門診討論室) 【全科人員】 1. 皮膚的照像 (相機與背景) 2. 七夕與夏季大三角	 
		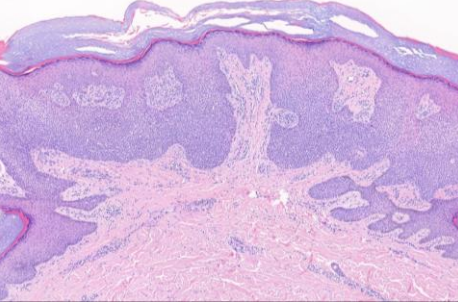 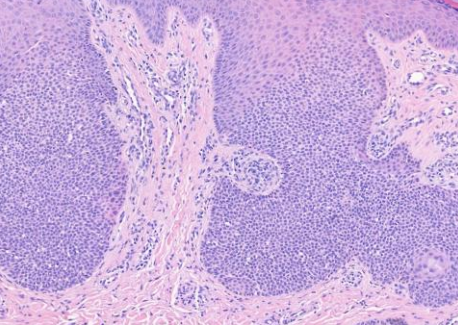 13:00-15:00	※ 臨床病理討論會 R2 張皓雲 / VS 李玉雲 (3F門診討論室) 【全科人員】	
			1. Skin, nose, excision: trichofolliculoma (The clinicopathology review of trichofolliculoma) /VS 趙曉秋	
			2. Skin, mental area, excision: angiolymphoid hyperplasia with eosinophilia (ALHE) / epithelioid hemangioma (EH) (The clinicopathology review of angiolymphoid hyperplasia with eosinophilia (ALHE) / epithelioid hemangioma (EH)) /VS 趙曉秋	
			3. Skin, occipital scalp, biopsy: metastatic mucinous carcinoma, compatible with mammary origin (The clinicopathology review of primary cutaneous and metastatic mucinous carcinoma) /VS 王德華	
			4. Skin, right neck, biopsy: lichenoid and spongiotic interface dermatitis (The clinicopathology review of multiple lichen planus-like keratosis (LPLK)) /VS 賴奕慈	
			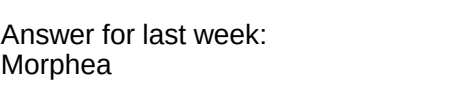 5. Skin, right hip, biopsy: slight spongiotic dermatitis with prominent dermal eosinophilia (The clinicopathology review of Wells syndrome (eosinophilic cellulitis)) /VS 趙曉秋	
			6. Skin, left anterior shin, biopsy: vessel with luminal thrombosis and partial destruction of the internal elastic lamina (The clinicopathology review of polyarteritis nodosa (PAN)) /VS 林謙	
四	08/20			
五	08/21	08:00-09:00	※ 住診教學 VS 劉威廷 (3F門診討論室) 【Clerks, PGYs, Rs】	
六	08/22			
日	08/23		※ 值班主治醫師查房	Answer for last week: Morphea