週	日期	時間	活動	Case of the week
一	09/07	08:15-09:00	※ 小科會 VS 許釗凱 (遺傳中心會議室) 【Rs】	A 14 y/o male with a 4.5cm tender subcutaneous nodule over left forearm for 1 year   
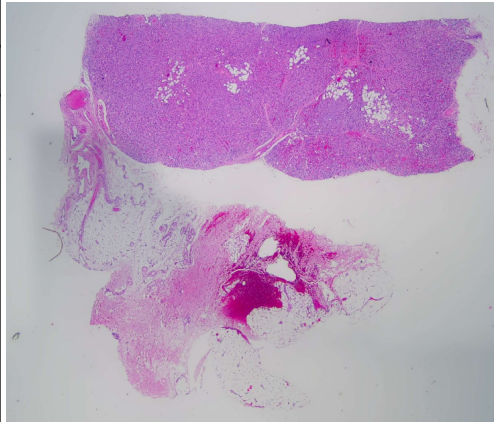

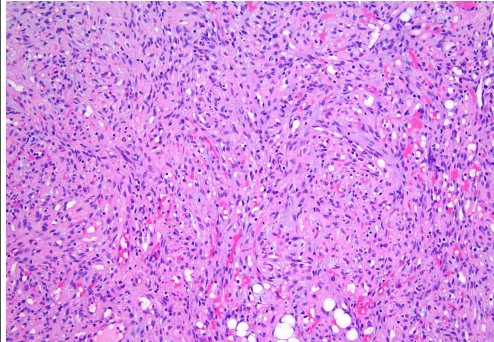

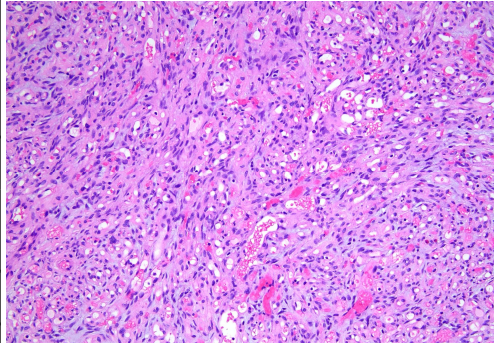

二	09/08	08:00-08:30	成大醫院生成式AI工具介紹與說明 陳培殷 特聘教授/資訊室主任 (3F門診討論室) 【全科人員】	
		08:30-09:00	※ 出院討論會 R1 林淳鈺 (3F門診討論室) 【全科人員】	
三	09/09	08:00-09:00	※ 住診教學 VS 杜威廷 (3F門診討論室) 【Clerks, PGYs, Rs】	
		13:00-15:00	※ 臨床病理討論會 R2 蘇宇昂 / VS 李玉雲 (3F門診討論室) 【全科人員】 1. Skin, cheek, left, excision: Basosquamous carcinoma. (The clinicopathology review of basosquamous carcinoma) /VS 王瀚棠 2. Skin, right leg, biopsy: Vasculitis in a small artery at the dermal-subcutaneous junction. (The clinicopathologic review of lymphocytic thrombophilic arteritis) /VS 劉威廷 3. Skin, upper arm, right, biopsy: Dermatitis with interstitial mucin deposition, compatible with papular granuloma annulare. (The clinicopathology review of papular granuloma annulare) /VS 許釗凱 4. Skin, vulvar protrusion, cut biopsy: Compatible with infantile perianal pyramidal protrusion (IPPP). (The clinicopathology review of infantile perianal pyramidal protrusion) /VS 楊朝鈞 5. Skin, neck, right, biopsy: Spongiotic psoriasiform and perivascular dermatitis. (The clinicopathology review of adult onset Still's disease) /VS 杜威廷 6. Skin, upper back, right, biopsy: Spongiotic psoriasiform dermatitis with abundant eosinophils, favor an allergic reaction. (The clinicopathology review of eosinophilic cellulitis) /VS 許釗凱	
四	09/10	08:00-08:30	※ 期刊討論會 R4 侯秉宸 / VS 趙曉秋 (3F門診討論室) 【全科人員】 Dermatology 2.0: Precision medicine for inflammatory skin diseases (J Eur Acad Dermatol Venereol. 2026 Mar;40(3):440-445)	
		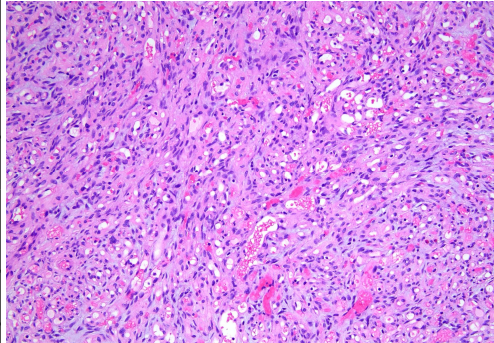 08:30-09:00	※ 期刊討論會 R3 鄭宇宸 / VS 趙曉秋 (3F門診討論室) 【全科人員】 Platelet-Rich Plasma Devices in Dermatology (Dermatol Clin. 2026 Jul;44(3):435-442)	
五	09/11	08:00-09:00	※ 住院醫師讀書會 Fitzpatrick 9e Ch. 62, 67, 69 R3 鄭宇宸 (3F門診討論室) 【Rs】	Answer for last week: Onychomatricoma
六	09/12		※ 值班主治醫師查房	
日	09/13	09:00-11:40	※ 115年度第3次雲嘉南區聯合病例討論會 (奇美醫院) 【全科人員】	