週	日期	時間	活動	Case of the week
一	09/28		※ 教師節放假	A 62 y/o male with a painful erythematous nodule on the left flank for 3 weeks.    
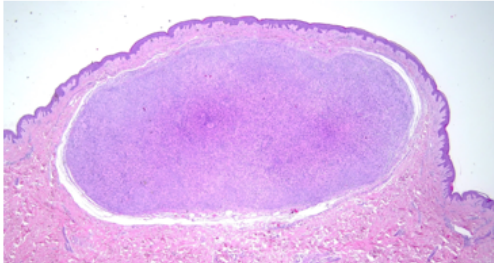

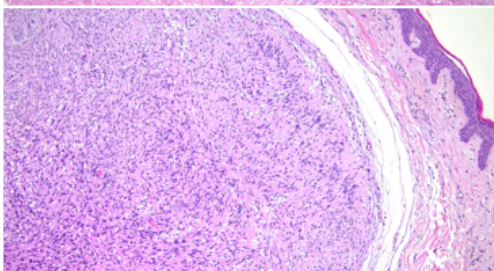

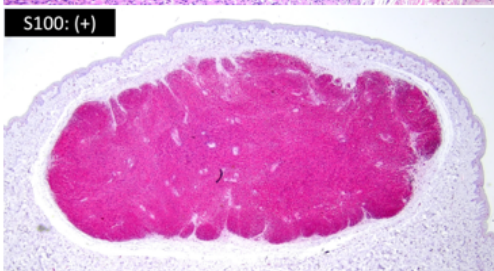

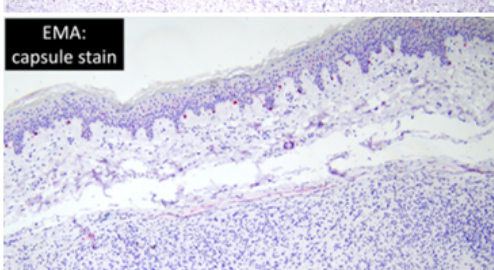

二	09/29	08:00-08:30	※ 外訓醫師報告 內科 R3 陳子涵 / VS 杜威廷 (3F門診討論室) 【全科人員】 KLHL24: From Epidermolysis Bullosa Simplex to Cardiomyopathy	
		08:30-09:00	※ Research seminar R1 陳宥任 / VS 楊朝鈞 (3F門診討論室) 【全科人員】 Risk of Pseudotumor Cerebri in Patients with Retinoid: Preliminary Results from The Real-World TriNetX Database	
三	09/30	08:00-09:00	※ 住診教學 VS 杜威廷 (3F門診討論室) 【Clerks, PGYs, Rs】	
		13:00-15:00	※ 臨床病理討論會 R2 蘇宇昂 / VS 李玉雲 (3F門診討論室) 【全科人員】	
			1. Skin, right flank, biopsy: compatible with cellular dermatofibroma, probably a deep form (The clinicopathology review of deep form cellular dermatofibroma)	
			2. Skin, right posterior thigh, biopsy: vacuolar interface dermatitis (The clinicopathology review of pityriasis lichenoides et varioliformis acuta)	
			3. Skin, left ear, biopsy: chondroderamitis nodularis helices (The clinicopathology review of chondroderamitis nodularis helices)	
			4. Skin, left axilla, excision: basal cell carcinoma (The clinicopathology review of pigmented basal cell carcinoma with adenoid features and features of fibroepithelioma of Pinkus)	
四	10/01	08:00-08:30	※ Research seminar VS 劉威廷 (3F門診討論室) 【全科人員】 My Research Update 2026	
		08:30-09:00	※ 期刊討論會 R2 蘇宇昂 / VS 王德華 (3F門診討論室) 【全科人員】 Breaking the therapeutic depth barrier: Single-session intralesional ALA-PDT versus topical ALA-PDT combined with CO2 laser for refractory verruca vulgaris-A randomized controlled pilot study (J Am Acad Dermatol. 2026 Jul 30:S0190-9622(26)03201-9.)	
五	10/02	08:00-09:00	※ 住院醫師讀書會 Fitzpatrick 9e Ch. 63 & 64 R2 蘇宇昂 (3F門診討論室) 【Rs】	Desmin (-). Answer for last week: Lichen sclerosis et atrophicus
六	10/03			
日	10/04		※ 值班主治醫師查房	