週	日期	時間	活動	Case of the week
一	08/03	08:00-08:45	※ R1 orientation 皮膚科常見的外科手術 VS 劉威廷 (3F門診討論室) 【Rs】	A 62 y/o female with several mildly painful erythematous atrophic plaques on bilateral shins for 1 year 
		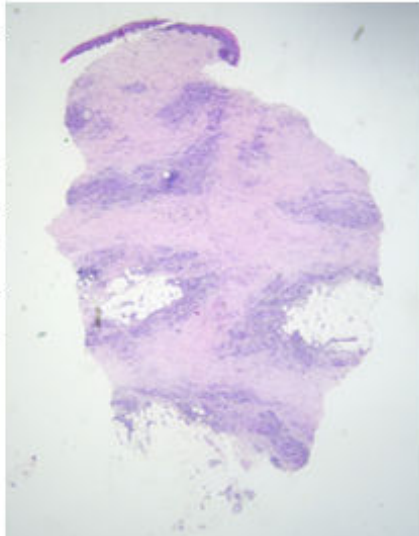 08:45-09:00	※ 皮美外讀書會 Approach to nail surgery VS 劉威廷 (3F門診討論室) 【Rs】	
		12:00-13:00	※ 皮膚癌團隊會議 (3F門診討論室) 【皮膚癌團隊成員】	
二	08/04		※ 臨床討論會 R3 李孟鈴、鄭宇宸 (3F門診討論室) 【全科人員】	
		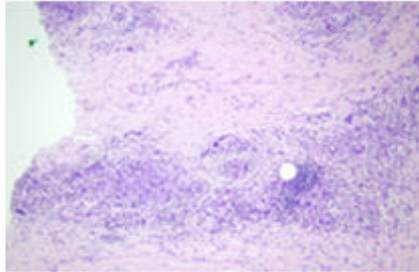 08:00-08:40	Clinical review of facial discoid dermatosis /VS 李玉雲 Angioimmunoblastic T-cell lymphoma /VS 李玉雲	
三	08/05	08:40-09:00	※ 出院討論會 R2 張皓雲 (3F門診討論室) 【全科人員】	
		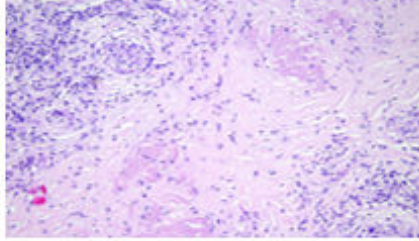 08:00-09:00	※ R1 orientation VS 楊朝鈞 (3F門診討論室) 【Rs】 住院醫師訓練計畫書說明 + Practical management of hair loss	
			※ 臨床病理討論會 R2 蘇宇昂 / VS 李玉雲 (3F門診討論室) 【全科人員】	
			1. Skin, cheek, left, excision: hidrocystoma. (The clinicopathology review of apocrine hidrocystoma) /VS 杜威廷	
			2. Skin, calf, left; biopsy: vascular proliferation with perivascular inflammation and hemosiderin deposition. (The clinicopathology review of acroangiodermatitis) /VS 林 謙	
			3. Skin, scrotum, right, punch biopsy: extramammary Paget disease. (The clinicopathology review of extramammary Paget's disease) /VS 王德華	
		13:00-15:00	4. Skin, elbow, left; excision: dermatofibroma with keloidal and hemosiderotic features. (The clinicopathology review of dermatofibroma with keloidal and hemosiderotic features) /VS 趙曉秋	
四	08/06		5. Skin, leg, right, biopsy: livedoid vasculopathy with features of leukocytoclastic vasculitis. (The clinicopathology review of livedoid vasculopathy with features of leukocytoclastic vasculitis) /VS 趙曉秋	
			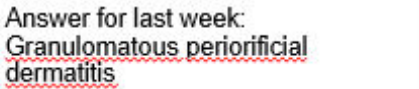 6. Skin, sole, left, excision: Kaposi sarcoma, nodular type. (The clinicopathology review of nodular Kaposi's sarcoma) /VS 林 謙	
		08:00-08:10	※ NP衛教 類天庖瘡 NP 王愛怡 / R2 張皓雲 (3F門診討論室) 【全科人員】	
		08:10-08:35	※ 皮膚外科期刊討論會 R2 蘇宇昂 / VS 劉威廷 (3F門診討論室) 【全科人員】 Mapping filler nodules: Ultrasound characteristics and clinical patterns in dermal filler complications (Dermatol Surg. 2026 Jun 1;52(6):571-575)	
五	08/07	08:35-09:00	※ 期刊討論會 R4 張藝瀚 / VS 劉威廷 (3F門診討論室) 【全科人員】 Efficacy of adjuvant anti-PD-1 antibody versus observation for resected nail apparatus melanoma (J Eur Acad Dermatol Venereol. 2026 Jun;40(6):e499-e502)	Answer for last week: Granulomatous periorificial dermatitis
		08:00-09:00	※ 住診教學 VS 劉威廷 (3F門診討論室) 【Clerks, PGYs, Rs】	
六	08/08			
日	08/09		※ 值班主治醫師查房	